# TC-99m-HMPAO SPECT in PARTIAL EPILEPSY; Interictal Study in Thirty-Three Patients

Serap Sütçü Saygı, M.D., Belkıs Erbaş, M.D., Abdurrahman Ciğer, M.D., Coşkun Bekdik, M.D., Turgut Zileli, M.D.,

Hacettepe University, School of Medicine, Departments of Neurology (SSS, AC, T2) and Nuclear Medicine (BE, CB)

## Turkish Neurosurgery 2 : 144 - 150, 1992

## SUMMARY:

Tc-99m HMPAO SPECT brain imaging was performed interictally in thirty three patients with partial seizures. Identification of areas of low perfusion was by visual inspection in all patients and additionally in 16 patients quantitative values were obtained. SPECT results were compared with the EEG and CT. In 27 patients (82%), SPECT demonstrated decreased regional cerebral perfusion. Localised pathology in one hemisphere was shown in 21 patients with SPECT (63.6%), in 14 with EEG (42%) and in 9 with CT (27.2%). The areas that showed decreased perfusion were mostly correlated with EEG and/or CT findings. Tc-99m-SPECT can be useful in lateralisation of the epileptic area, especially in candidates for surgery.

## **KEY WORDS:**

Partial epileps, SPECT, regional cerebral blood flow, Tc-99m-HMPA.

#### INTRODUCTION

In the last 10 years, parametric images of physiological brain processes such blood flow and metabolism can be obtained by the introduction of positron emission tomography (PET) and single photon emission computed tomography (SPECT) (11,28).

For 50 years, it has been known that cerebral blood flow increases during epileptic seizures in man (17,19,36,37). Also PET and SPECT ictal studies in epileptics have shown increased regional cerebral metabolic rate (rCMR) and regional cerebral blood flow (rCBF) in the epileptic focus (32,43,44,46). In the interictal studies, more conflicting results were obtained, most studies demonstrating regional perfusion decreases (6-8,12,19,27,30,31,43,48,49) but some showing increases (22,23,41).

When surgical intervention is considered for

patients with refractory complex partial seizures, studies for lateralisation and localisation of epileptic tissue are necessary. PET and SPECT studies showed that these techniques could help to determine the epileptic area. Since PET scanning is complex, very expensive and likely to remain restricted to a few major centres, interest has grown in the potential of SPECT for the study of brain function in epilepsy.

New radiopharmaceuticals such as Technetium-99m hexamethylpropyleneamine oxime (Tc-'m-HMPAO) cross the blood brain barrier and distribute in the brain in proportion to regional blood flow (1.33.42). In most studies, rCBF and brain metabolism are closely linked (5.18.34.39). With Tc-99m-HMPAO SPECT brain images reflect rCBF and regional brain metabolism. We report experiences with Tc-99m-HMPAO SPECT in thirty-three patients with partial epilepsy. These interictal SPECT results were compared with electroencephalography (EEG) and computerized tomography scan (CT) for evaluation for the value of determining of epileptic focus.

# MATERIAL and METHOD

Patient population:

Thirty-three patients (19 female) with partial epilepsy meeting the selection criteria of the

International League Against Epilepsy (ILAE) (9.10) underwent interictal Tc-99m-HMPAO-SPECT. The patients had a mean age of 315 years (range 18-60) and the duration of illness was 158 years (range 1 month-45 years). The probable cause was head trauma in 13 patients (cases 5.6.7.8.14.15.18.19.21.23.25.27.30), febrile convulsions in 4 patients (cases 6.17.24.33), and meningitis in one (case 13). Other chinical features of the patients are shown im Table 1).

## Table 1 : Clinical, EEG, CT and SPECT findings of thirty three patients with partial epilepsy.

Case			Duration of illness		Frequency	Anticonvul-			
No	Sex	Age	(year)	seizure	of seizure	sant	EEG	СТ	SPECT
1	F	23	16	SP*	very rare	DPH, Clon.	L PCT focus	Normal	L FP I ,R P I
2	М	20	5	CPE*	frequent	CBZ, Clon.	Bil. T. Par. act.	Normal	RTI
3	F	27	24	CPE	frexuent	CBZ	Bil. T. E. act.	Normal	R FT, L T I
4	М	39	18	CPE	frequent	DPH	Bil. T. foci	Min. Atrofi	irregular uptake
5	M	46	45	CPE*	frequent	CBZ, Prim.	L mid T. focus	Normal	Normal
6	М	24	17	CPE*	very frequent	CBZ, Prim.	Bil. T.E.act.	Normal	L.T. I
7	М	53	13	CPE*	rare	DPH, CBZ, Clon.	Bil. T. focus	Min. Atrofi	L T. I
8	Μ	28	3mo.	CPE*	rare	DPH	Normal	L PO lesion (Tm.?)	L TPO I
9	F	23	13	CPE	frequent	CBZ, Prim.	L CT. focus	Normal	L TO I
10	F	25	18	SP*	rare	DPH	Normal	Normal	L F. I
11	М	29	17	CPE	frequent	CBZ, BP, Prim.	Bil. F.T.E. act.	Normal	Bil. F. I
12	F	31	10	CPE	rare	CBZ	L T. Par. act.	Normal	L FP I
13	м	19	8	CPE	frequent	CBZ,Sod. Val.	R T., L FCT. focus	Normal	Normal
14	М	42	2	CPE	frequent	CBZ	Bil. FT. Par. act.	Bil. hipodenceles.	Irregular uptake
15	М	21	16	CPE*	rare	CBZ,DPH, Clon.	R FCT. focus	R TO infarct	RTOI
16	М	37	17	SP*	rare	DPH	Bil. FTP. par. act.	Normal	L TO I
17	М	18	10	CPE	frequent	CBZ,Prim.	L FT focus	L cystic les.	LTI
18	М	30	23	SP*	very rare	PB,DPH	L F. focus	L F. porencs. cyst	LFI
19	М	60	10	CPE*	very rare	_	Bil. T. par. act.	L T. atrophy	LPTI
20	F	35	1mo.	CPE*	frequent	DPH,PB	Normal	R FP hipodence les.	R TPO I
21	М	36	13	SP*	very frequent	DPH	R CPT focus	Normal	R TPO I
22	F	29	13	CPE	frequent	CBZ	Bil. FCT.E. act.	Normal	LTI
23	М	43	31	CPE*	very frequent	DPH.CBZ	Bil. CT. par. act.	L F.cronic inf.	LFTI
24	F	30	10	CPE	frequent	CBZ	Bil. T. E. act.	Normal	LT.I
25	F	18	17	CPS*	very frequent	CBZ,PB	Bil. FT. par. act.	Normal	L FPT I
26	F	27	25	CPE	very frequent	CBZ	Normal	Normal	LFTI
27	F	31	27	CPE*	frequent	CBZ,PB	L T. focus	L T. atrophy	LTPI
28	F	32	12	CPE*	very rare	CBZ	Normal	Normal	Normal
29	м	47	12	CPE*	very rare	CBZ,DPH	Normal	Normal	L PTO I
30	M	32	19	CPE*	frequent	DPH,CBZ	R.T.focus	Normal	RTI
31	м	40	35	SP*	very rare	DPH	Normal	Normal	Normal
32	F	23	12	SP*	frequent	DPH	generalized slow act.		Normal
33	M	23	16	CPE*	very frequent	DPH,CBZ,Na.Val.	•	Normal	Normal

## Abbreviations :

CBZ :Carbamazepine DPH : Diphenylhydantoin, Na Val : Sodium Valproat PB : Phenobarbital Clon : Clonazepam Prim : Primidone T : Temporal F : Frontal C : Central P : Parietal o : Occipital Bil : Bilateral E : Epileptiform Act : Activity Par : Paroxysmal SP : Simple partial CPE : Complex partial epilepsy \* : Secondary generalized seizures Very rare : maximum 1 seizure in a year Rare : 2-10 seizures in a year Frequent : 1-5 seizures in a month Very frequent: seizures approximately every day

The control group consisted of 5 healthy persons who had a mean age of 38 (range 3-51). Fifteen patients in the "SPECT in schizophrnia" study (26) were chosen as a second control group.

## METHOD:

An 8-channel Grass model 8 electroencephalograph with scalp electrodes was used on all patients. 182 EEGs of 33 patients were reviewed for determination of the epileptic focus. The interval between the EEG and SPECT was maximum 5 months. CT scans with and without intravenous contrast material were done on all patients.

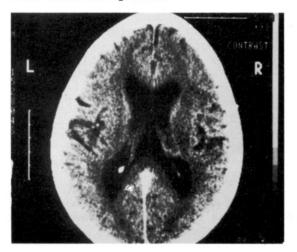

Fig 1: A) CT of patients 19 showing left temporal atrophy.

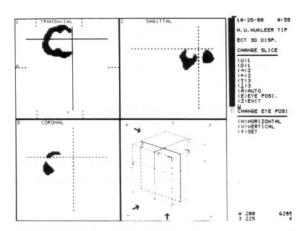

Fig 1 : B) Decreased rCBF in the left temporoperietal region was shown by brain SPECT of the same patient.

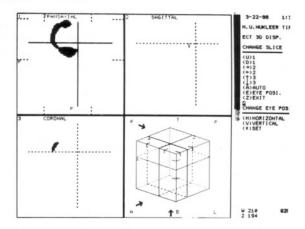

Fig 2: Brain SPECT of patients 25: When CT was normal brain SPECT showed decreased rCBF in the left frontotem poroparietal region.

**SPECT :** The patients were placed in a quiet room. HMPAO was prepared according to the manufacturer's recommendations by adding 20-30 mCi 99 m pertechnetate. The tracer was given intravenously (i.v) in the dosage of 15-20 mCi. Using a single head rotating gamma camera data acquisition started 10 min. after the i.v. injection. A parellel all purpose collimator of low resolution was used. Data was obtained in 60 projections through 360° each projection was stored as a 64x64 matrix with a pixel size of 5.6 mm. The acquisition time was set at 30 sec/projection. The date was preprocessed using a 5-point smoothing filter prior to reconstruction. Attenuation correction was not performed. Transverse, sagittal and coronal images were generated in a thickness of 11.2 mm.

Areas showing decreased perfusion were interpreted visually. Additionally, the asymmetry index (Al) was calculated using mean counts/pixel in the ROI of the defected area and contralateral areas for 16 patients using the method "Region of Interest" (ROI) (16).

Al was also calculated for control groups.

For the statistical analysis of data, the MacNemar test was used. Difference of mean asymmetry index between patient and control group was defined using unpaired Student's t-test.

#### RESULTS

The results are shown in Table 1.

The lateralisation with clinical features of seizures was made on anly 7 patients (21.2%) (cases 1.10.16.18.21.23.32).

In 14 cases (cases 1,4,5,7,9,12,13,15,17,18,21, 27,30,33) the epileptic focus could be identified by EEG with scalp electrodes (42.4%). The EEG showed bilateral foci in three cases (cases 4,7,13) and was normal in 6. In the rest of the patients, the EEG showed bilateral nonspecific paroxysmal discharges (Table 1).

CT was normal in 21 patients (63.7%). CT scans of 12 patients were pathological (36.3%) and in 9 of these the pathology localised in only one hemisphere (27.2%).

When Al showed values of 10 or higher it was considered pathological (38). The mean value of Als for 5 healthy subjects was 4+0.7; for schizophrenic cases, 2.06+1.7.

Twenty-seven patients had a region of focal hypoperfusion (82%). A focal or lateralized hypoperfusion in only one hemisphere was seen on the SPECT of 21 patients (63.6%). In 4 cases SPECT showed hypoperfusion homologous regions of the hemispheres. Irregular uptake was shown in 2 patients. SPECT was normal in 6.

Postictal SPECT was obtained in cases 11 and 32 (cases 11 also had hypoperfusion in the same area shown by interictal SPECT), Case 32 had only postictal SPECT and it was normal. The comparison of SPECT with EEG and CT is summarized in Tables 2 and 3. For the detection of pathology. SPECT is more valuable than CT (X<sup>2</sup> = 11.52941, sensitivity: 40.7%, specificity 83.3%, positive predictive value: 91.7%, negative predictive value: 23.8%). SPECT and EEG had no significant difference in detection of pathology  $(X^2 = 0.12)$  (sensitivity: 85.2%, specificity: 33.3%, positive predictive value: 85.2%, negative predicting value: 33.3%). In lateralistaion, differences between EEG and SPECT were significant  $(X^2 = 4.9)$  (sensitivity: 83.3%, specificity: 47.1%, positive predicting value: 35.7%, negative predicting value: 88.9%).

Table 2 : Comparison of SPECT with EEG

		Bilateral	SPECT Unilateral	Normal
	Bilateral	5 (15.5%)	9 (27.2%)	2 (6%)
EEG	Unilateral	1 (3%)	8 (24.2%)	2(6%)
	Normal	-	4 (12.1%)	2 (6%)

Table 3 : Comparison of SPECT with CT

		Bilateral	SPECT Unilateral	Normal
	Bilateral	2 (6%)	1 (3%)	_
CI	Unilateral	-	8 (24.2%)	1 (3%)
	Normal	4 (12.2%)	12 (36.6%)	5 (15.5%)

Table 4 : Interictal studies with SPECT

Number of cases		Tracer	rCBF	
1		IMP	I Kuhl (1982)	
18	IV	Xe-133	12/18   Bonte (1983)	
8		IMP	7/8   Uren (1983)	
3		IMP	2/3   Bruine (1986)	
4		HIPDM	3/4   Lee (1986)	
15	Tc-99 m	HMPAO	12/15   Biersack (1986)	
10	Tc-99 m	HMPAO	5/10   Stefan (1987)	
45	Tc-99 m	HMPAO	29/45   Rowe (1986)	
6	Tc-99 m	HMPAO	6/6 I Ell (1989)	

#### DISCUSSION

Interictal PET and SPECT studies usually show decreased regional hypometabolism, rCBF (6-8.12,27,31,40,43,46,48): but Hougaard at al, and Sakai et al, reported increased rCBF in epileptics with Xe-133 in the interictal period (23,41). In recent studies with patients who had partial seizures, it was reported that epileptics had increased rCBF at 5 percent (22). None of our patients had increased rCP. Other interictal SPECT studies are summarized in Table 4.

What is the reason for the decreased rCBF?

Pathological studies of the surgical specimens showed hamartoma focal gliosis or hipocampal sclerosis correlating with PET and/or SPECT findings in epileptics (14.31.44). Autopsies or surgical specimens from epileptics also showed arteriovenous malformations, astrocytoma or glioma (15).

Pathological dendrites, microvasculatory changes (thickness of the basal laminae, decreased endothelial mitochondria) and synaptic abnormalities were reported in the ultrastructural pathological study of the epileptic hippocampus (4.25).

Magnetic resonance imaging (MRI) can show glioma or mesial temporal sclerosis in epileptics when CT scans are normal (20.24.29.35.43.46).

Decreased rCBF is probably due to neuronal loss and/or microvasculatary changes.

#### SPECT and EEG

EEG with scalp electrodes helped to determine the epileptic focus in 14 patients (42.4%). Although we could not perform advanced electropysological studies such as long term monitorisation or EEG with deep electrodes because these techniques were no available and our patients are not candidates for surgery at present. On the other hand, we were lucky to review an average of 5 EEGs for each patient. We found that decreased rCBF shown by SPECT was larger than the epileptic focus shown by EEG. In the experimental animal model, when the convulsant drug was applied topically to the brain, it was shown by the contact auto radiography that the metabolism of the larger

148

area was changed (7).

Case 1 had right parietal hypoperfusion in addition to the left frontoparietal hypoperfusion correlating with the EEG and clinical findings. Other interictal SPECT and PET studies also showed hypometabolism of the distant areas (11,30,32,45). The exact mechanism is not known but. Theodore et al. claimed thet some anticonvulsant drug might be responsible (45).

#### SPECT and CT

It was reported that CT could demonstrate pathology in 30-50 percent of patients with partial epilepsy (34,36). In our study. CT showed pathology in 12 patients (36.%): localized in one hemisphere in 9(27%).

In all patients (except case 32). SPECT showed hypoperfusion on the same localization found pathological by CT, but covering a larger area. Other reports, like ours, found areas showing decreased perfusion larger than the lesion shown by CT (45-47). The cause may be different spatial resolutions between the SPECT and CT.

Case 32 had right frontal haematoma due to a small arteriovenous malformation. The postictal SPECT was normal. Ictal increasing might begin to decrease and the relative decreased perfusion seen as a normal perfusion could be obtained (3).

In our study. SPECT was found to be superior to CT scan for detection of pathology and to EEG with scalp electrodes for lateralization of epileptic focus (SPECT 63.6%, EEG 42.4%, CT 27.2%). It is difficult to compare our findings with the results of other reports because of the different tracers, number of patients and EEG technique. Stefan et al. reported on ten patients with partial epilepsy to whom were applied interictal PET, CT, MRI, Tc-99 m-HMPAO SPECT, EEG (43). Their study showed lateralized pathology in 10 patients with PET, 8 with MRI, 7 with EEG, 5 with SPECT, 3 with CT. Superiority of EEG to SPECT was probably due to EEG with long term monitorisation and sphenoidal electrodes. Other reports agreed that SPECT and PET are superior to CT (15.21.30.43:46:47:49).

#### Correspondence: Dr. Serap Sütcü SAYGI Yüksel Caddesi, 41/5 Yenişehir, Ankara - TÜRKİYE

#### REFERANCES

- Abdel-Dayem HM, Sadek SA, El Sayed M, et al E: Tc-99 m HMPAO images (planar and SPECT) of the human brain. Clin Nucl Med. 13:139-143, 1988
- Abou-Khalil BW, Siegel GJ. Sackellares JC. et al: PET studies of cerebral glucose metabolism in chronic partial epilepsy. Ann Neurol. 22:480-486; 1987
- 3. Ackermann RF. Engel J. Phelps ME: Identification of seizure mediating brain structures with the deoxyglucose method: studies of human epilepsy with positron emission tomography. and animal seizure models with contact autoradiography. In: Delgado-Escueta AV, Ward AA, Woodburry DM, Porter RJ (eds). Advances in Neurology. New York, Raven Press, 1986, 44:921-934
- Babb TL, Brown WJ: Neuronal, dendritic, and vascular profiles of human temporal lobe epilepsy correlated with cellular physiology in vivo. In: Delgado-Escueta AV, Ward AA. Woodbury DM. Porter RJ (eds). Advances of Neurology (vol.44). New York, Raven Press, 1986; pp:949-966
- Bernardi S, Trimble MR. Frackowiak RSJ, et al: An interictal study of partial epilepsy using PET and the oxygen-15 inhalation technixue. J Neurol Neurosurg Psychiat. 46:473-477; 1983
- Biersack HJ, Stefan H, Reichman K, et al: Brain imaging with Tc-99 m HMPAO SPECT. CT, and NMR results in epilepsy (abstract). J Nucl Med 27:1028:1986
- Bonte FJ, Stokely EM, Devous MD, et al: Single photon tomographic study of regional cerebral blood flow in epilepsy. A preliminary report. Arch Neurol. 40:267-270; 1983
- Bruine JF, van Royen EA, van Weeren F, et al: Functional brain imaging with 1123-amphetamine. first experience in the Netherlands. Clin Neurol, Neurosurg. 8-4:253-261; 1986
- Commission on classification and terminology of the International League Against Epilepsy: Proposal for revised clinical and electroencephalographic classification of epileptic seizures. Epilepsia. 22:489-520; 1981
- Commission on classification and terminology of the International League Against Epilepsy: Proposal for classification of epilepsies and epileptic syndromes. Epilepsia. 26 (3): 268-278; 1985
- 11. Editorial: SPECT and PET in epilepsy. The Lancet, 21:135-137: 1989
- 12. Ell PJ, Costa DC: Role of routine functional brain imaging in temporal lobe epilepsy. Lancet, 29:959; 1989
- Engel J, Kuhl DE, Phelps ME, et al: Local cerebral metabolism during partial seizures. Neurology. 33:400-413: 1983
- Engel JR: metabolic patterns of human epilepsy: clinical observations and possible animal correlates. In: Baldy-Moulinier M. Ingvar DH. Meldrum BS, eds. Cerebral blood flow, metabolism and epilepsy. London, John Libby, 1983: pp:6-18

- Falconer MA. Cavanagh JB: Clinicopathological considerations of temporal lobe epilepsy due to small focal lesions. Brain 82:482-504; 1959
- Franck G, Sadzot B, Salmon E, et al: Regional cerebral blood flow and metabolic rates in human focal epilepsy and status epilepticus. In: Delgado-Escueta AV, Ward AA, Woodbury DM. Porter RJ (eds). Advances in Neurology. New York, Raven Press, 1986; 44: 935-948
- Gibbs F, Lennox WG, Gibbs EL: Cerebral blood Flow preceding and accompanying epileptic seizures in man. Arch Neurol Psychiat. 32:257-272; 1934
- Grandie PL, BaronJC, Soussaline F, et al: Coupling between regional blood flow and oxygen utilization in the normal human brain: a study with positron tomography and oxygen 15. Arch Neurol., 40:230-236; 1983
- Grant FC, Spitz EB, Shenkin HA, et al: The cerebral blood flow and metabolism in idiopathic epilepsy. Trans Am Neurol Assoc. 72: 82-85: 1947
- Grant R, Hadley DM, Condon B, et al: MRI in the management of resistant focal epilepsy: pathological case report and experience of 12 cases. J Neurol Neurosurg Psychiat. 50:1529-1532; 1987
- Holmes MD, Kelly K, Theodore WH: Complex partial seizure: correlation of clinical and metabolic features. Arch Neurol. 45:1191-1193; 1988
- Homan RW, Devous MD, LeRoy RF, et al: Interictal focal cerebral blood flow elevations in partial seizures. Neurology, 39 (Suppl 1): 300; 1989
- Hougaard K, Oikawa T, Sveinsdottir E, et al: Regional cerebral blood flow in focal cortical epilepsy. Arch Neurol. 33:527-535; 1976
- Jabbari B, Gunderson CH, Wippold F, et al: MRI in partial complex epilepsy. Arch Neurol. 43:869-872; 1986
- Kasantikul V, Brown DJ, Oldendorf WH, Crandall PH: Ultrastructural parameters and limbic microvasculature in human psychomotor epilepsy. Clin Neuropathol. 2:171-178; 1983
- Kumbasar H, Erbaş B, Bekdik C, et al: Regional blood flow imaging in schizophrenia using Tc-99 m HMPAO with SPECT. Abstract book of VIII. World Congress of Psychiatry, Athene, 1989; pp:79
- Kuhl DE, Barrio JR, Barrio JR, Huang SC, et al: Quantifying local cerebral blood flow by IMP tomography. J. Nucl Med. 23:196-203; 1982
- Lassen NA, Sveinsdottir E, Kanno I, et al: A fast moving SPECT for rCBF studies in man. J. Comput. Assist. Tomogr. 2:661-662; 1978
- Latack JT, Abou-Khalil BW, Siegel GJ, et al: Patients with partial seizures: evaluation by MR, CT and PET imaging. Radiology, 159: 159-163; 1986
- Lavy S, Melamed E, Portnoy Z, Carmon A: Interictal regional cerebral blood flow in patients with partial seizures. Neurology 26:418-422; 1976
- Lee BI, Markand ON, Siddiqui AR, et al: SPECT brain imaging using HIPDM: intractable complex partial seizures. Neurology. 36:1477-1477; 1986
- Lee BI, Markand ON, Wellman HN, et al: HIPDM-SPECT in patients with medically intractable complex partial seizures: ictal study. Arch Neurol. 45:397-402, 1988.

- Leonard JP. Nowotnik DP. Neirinckx RD: Technetium-99m-d. 1-HM-PAO: a new radiopharmaceutical for imaging regional brain perfusion using SPECT-a comparison with iodine-123 HIPDM. J Nucl Med. 27:1819-1823; 1986
- Mazziotta JC, Engel J: Advanced neuro-imaging techniques in the study of human epilepsy: PET, SPECT and NMR-CT. In: TA, Meldrum BS (eds): Recent advances in epilepsy. London, Livingstone, 1985, pp: 65-100
- McLachlaan RS, Nicholson RL, Black S, et al: NMR imaging, a new approch to the investigation of refractory temporal lobe epilepsy. Epilepsia. 26(6):555-562; 1985
- Penfield W, von Santha K. Cipriani A: Cerebral blood flow during induced epileptiform seizures in animals and man. J Neurophysiol 2:257-267; 1939
- 37. Penfield W, Jasper H: Epilepsy and the functional anatomy of the brain. Boston, Little Brown and Co., 1954
- Perani D, Di Piero V, Vallar G, et al: Tc-99 m HMPAO SPECT study of regional cerebral perfusion in early Alzheimer's disease. J Nucl Med. 29:1507-1514; 1988
- raichle ME, Grubb RL, Mokhtar HG, et al: Correlation between regional cerebral blood flow and oxidative metabolism. Arc Neurol. 33:523-526; 1976
- Rowe CC, Berkowic SF, Austin M, et al: Postictal SPECT in Epilepsy. Lancet, 18: 389-390; 1989
- Sakai F, Meyer S, Naritomi H, Hsu MC: Regional cerebral blood flow and EEG in patients with epilepsy. Arch Neurol. 35:648-657; 1978.

- 42. Sharp PF. Smith FW. Gemmell HG. et al: Technetium-99m HM-PAO stereoisomers as potential agents for imaging regional cerebral blood flow: human volunteer studies. J Nuc Med. 27:171-177; 1986
- Stefan H. Pawlik G. Bocher-Schwarz HG. et al: Functional and morphological abnormalities in temporal lobe epilepsy: a comparison of interictal and ictal EEG, CT. MRI, SPECT and PET. J Neurol. 234:377-384, 1987
- 44. Theodore WH. Newmark ME. Sato S. et al: [18 F] Fluorodeoxy glucose Positron Emission Tomography in refractory complex partial seizures. Ann Neurol, 14:429-437, 1983.
- Theodore WH, Newmark ME, Sato S, et al: [18 F] Fluorodeoxy glucose PET in refractory complex partial seizures. Ann. Neurol. 14: 429-437; 1983
- Theodore WH, Dorwart RH, Holmes MD, et al: Neuroimaging in refractory partial seizures: comparison of PET, CT, and MRI. Neurology. 36:750-759: 1986
- Theodore WH. Holmes MD. Dorwart RH. et al: Complex partial seizures: cerebral structure and cerebral function. Epilepsia, 27 (5): 576-582: 1986
- 48. Uren RF. Magistretti PL. Royal HD. et al: SPECT: a method of measuring cerebral blood flow in three dimensions (preliminary results of studies in patients with epilepsy and stroke). Med J Aust. 1:411-413: 1983
- 49. Valmier J. Touchon J. Daures P. et al: Correlations between cerebral blood flow variations and clinical parameters in temporal lobe epilepsy: an interictal study. J Neurol Neurosurg Psychiat. 50:1306-1311: 1987