

Primary Pineal Malignant Melanoma -Illustrated Review

Primer Pineal Malign Melanom - Görsellerle Gözden Geçirme

Ahitagni BISWAS¹, Pritee B CHAUDHARI¹, Sujith Kumar M¹, Elanthenral SIGAMANI², Meher Chand SHARMA², Samir Kumar KALRA³, Pramod Kumar JULKA¹, Goura Kishor RATH¹

¹All India Institute of Medical Sciences, Departments of Radiotherapy and Oncology, New Delhi, India ²All India Institute of Medical Sciences, Departments of Pathology, New Delhi, India ³Sir Ganga Ram Hospital, Department of Neurosurgery, New Delhi, India

Corresponding Author: Ahitagni BISWAS / E-mail: dr_ahitagni@yahoo.co.in

ABSTRACT

AIM: Primary pineal melanoma is a rare tumor. We herein review the histogenesis, pathology, radiology and therapeutic options of this rare tumor.

MATERIAL and METHODS: We conducted a PUBMED search using a combination of keywords such as "primary pineal melanoma", "CNS melanoma", and "pineal tumor" and identified 16 cases of primary pineal melanoma. Clinical features, pathologic characteristics and treatment details of these patients were noted from respective case reports. We also describe a case of a 45-year-old Indian woman with primary pineal melanoma treated with a combination of surgery and post-op radiation.

RESULTS: The median age at presentation is 50 years. Median duration of symptoms is 6 weeks. Common symptoms at presentation include headache (58.8%), personality changes (41.2%), gait disturbance (35.3%) and Parinaud's syndrome (29.4%). Surgery, radiotherapy and chemotherapy have been used in 29.4%, 47.1% and 23.5% of patients respectively. Median overall survival is 56 weeks. Leptomeningeal dissemination and ventricular ependymal spread were noted in 70.6% and 35.3% patients, respectively.

CONCLUSION: Combined modality treatment comprising maximal safe surgery and post-operative radiation should be preferred in patients with localized pineal melanoma without leptomeningeal dissemination. Taking a cue from other subsites of melanoma, chemotherapy can perhaps be deferred until recurrence.

KEYWORDS: Primary, Pineal, Melanoma, Tumor

ÖΖ

AMAÇ: Primer pineal melanom nadir bir tümördür. Burada, bu nadir tümörün histogenezi, patolojisi, radyolojisi ve terapötik seçeneklerini gözden geçirdik.

YÖNTEM ve GEREÇLER: 'Primer pineal melanom', 'MSS melanomu' ve 'pineal tümör' gibi anahtar sözlerin bileşimini kullanarak bir PUBMED araması gerçekleştirdik ve 16 primer pineal melanom olgusu tanımladık. Bu hastaların klinik özellikleri, patolojik özellikleri ve tedavi ayrıntıları ilgili olgu raporlarında kaydedildi. Ayrıca cerrahi ve postoperatif radyasyonun bir kombinasyonuyla tedavi edilen primer pineal melanomlu 45 yaşında Hintli bir kadını sunuyoruz.

BULGULAR: Medyan başvuru yaşı 50 idi. Medyan belirti süresi 6 haftaydı. Başvuruda sık görülen belirtiler arasında baş ağrısı (%58,8), kişilik değişiklikleri (%41,2), yürüme bozukluğu (%35,3) ve Parinaud sendromu (%29,4) vardı. Hastaların sırasıyla %29,4, %47,1 ve %23,5'inde cerrahi, radyoterapi ve kemoterapi yapılmıştı. Medyan genel sağkalım 56 haftaydı. Leptomeningeal yayılım ve ventriküler ependimal yayılım hastaların sırasıyla %70,6 ve %35,3'ünde görülmüştü.

SONUÇ: Leptomeningeal yayılım olmadan, lokalize pineal melanomlu hastalarda maksimum güvenli cerrahi ve postoperatif radyasyon içeren kombine modalite tedavisi tercih edilmelidir. Diğer melanom bölgeleri dikkate alınarak, kemoterapi nüks zamanına kadar geciktirilebilir.

ANAHTAR SÖZCÜKLER: Primer, Pineal, Melanom, Tümör

ABBREVIATIONS: CNS: central nervous system, **MRI:** magnetic resonance imaging, **HMB 45:** human melanoma black 45, **CSF:** cerebrospinal fluid, **CT:** computerized tomography, **EMA:** epithelial membrane antigen, **GFAP:** glial fibrillary acidic protein.

INTRODUCTION

Primary pineal gland tumors represent 0.4-1% of intracranial tumors in adults and 3-8% of intracranial tumors in children (7, 12). Tumors of pineal region are of varied histology: germinoma (50%), teratoma (15%), choriocarcinoma (5%), pineal parenchymal tumor (15%) and others like glioma, meningioma, mesenchymal tumors and metastatic tumors (12,15). Melanocytic tumor is the rarest of the pineal region tumors. Intracranial melanocytic tumors are commonly metastatic, accounting for the third largest group of central nervous system (CNS) metastases in adults (1). Primary central nervous system melanoma accounts for only 0.07% of all intracranial neoplasms (16). Primary central nervous system melanoma of pineal region is an exquisite rarity with only sixteen cases reported till date in available literature. We herein discuss the clinico-pathological features, radiology and treatment options of this enigmatic tumor citing a case of primary pineal melanoma treated with surgery followed by post-operative radiation.

REVIEW of LITERATURE

Incidence

Intracranial melanocytic tumors can be broadly divided into primary CNS melanoma, metastatic melanoma to CNS and melanocytic variant of other CNS tumors (14). Primary pineal melanoma is a rarity and constitutes 3.6% of all primary intracranial melanomas (15). Primary pineal malignant melanoma was first reported by Ogle in 1899, but even a century later only 17 such cases have been documented worldwide (1, 19).

Symptomatology

Pineal region tumors commonly present with features of raised intracranial tension like headache, vomiting and seizure. Symptoms may also be due to midbrain compressioncerebellar or sensorimotor disturbance; obstructive hydrocephalus due to compression of the aqueduct of Sylvius; hormonal imbalance due to hypothalamic involvement or perturbation of melatonin secretion- precocious puberty or hypogonadism. Patients may also present with Parinaud's syndrome characterized by a triad of deficient upgaze, convergence retraction nystagmus and pupillary light reflex near dissociation due to compression of tectal plate by tumor (12).

Histogenesis

Primary intracranial melanoma may arise from melanoblasts accompanying the pial sheaths of vascular bundles or from neuroectodermal congenital rests (14, 20). Meninges separating the lobes of the pineal gland normally contain several melanocytes that may give rise to melanoma after malignant transformation (13, 25).

Pathology

Gross pathology usually shows diffuse pineal involvement and in some instances even complete replacement of the gland by a dark, encapsulated tumor. Foci of hemorrhage and necrosis are common. Leptomeningeal, ventricular and intraparenchymal invasion are frequently associated with high-grade lesion (11, 13, 19). Primary pineal malignant melanoma however remains confined to the CNS and there has been no report of extracranial dissemination till date.

Definitive diagnosis relies on histological appearance (presence of intracellular melanin), immunohistochemistry profile and ultrastructural features of the tumor. On microscopy, large pigmented cells growing in loose nests or sheets with varying degrees of pigmentation- from dense to amelanotic, highly variable cytological atypia, mitotic activity and necrosis, increased MIB-I labeling index (>3%) and invasion of surrounding CNS tissue are usually discerned. Electron microscopy reveals neoplastic cells with irregular nuclei and a variety of melanotic granules, ranging from premelanosomes to Type IV melanosomes (21). Immunohistochemical positivity to HMB 45, S-100 and Melan A are noted in majority of the tumors (1). The differential diagnosis includes other melanotic tumors of this region- meningeal melanocytoma, pineal analge tumor, melanotic neuroectodermal tumor, melanotic ganglioglioma (5). CSF cytopathology showing atypical cells with pleomorphic nuclei and strongly eosinophilic cytoplasm may be suggestive of malignant melanoma. This may be confirmed by immunohistochemistry panel of HMB 45 and Melan A (4, 24). There might be occasional cases when pineal biopsy report is noninformative but CSF cytology shows atypical cells immunopositive for HMB45 & Melan A, aiding in diagnosis (4).

Radiology

Melanocytic neoplasms appear iso- to hyperdense with homogenous contrast enhancement with or without abnormal calcification on CT scan of brain. Pre-operative MRI helps in diagnosis, assessment of extent of lesion and classification of intracranial melanomas into melanotic and amelanotic types. The melanotic type contains more than 10% of melanin containing cells. The paramagnetic property of melanin is responsible for shortened T1 relaxation time rendering this group hyperintense on T1-weighted images, hypointense on T2-weighted images and isointense or hyperintense on proton density weighted MR images. Amelanotic type contains less than 10% melanin containing cells and is hypointense on T1- and hyperintense on T2weighted MR images (1, 9). In a study of 42 patients with intracranial metastatic melanoma by Isiklar et al, 24% patients had a melanotic pattern, 38% had an amelanotic pattern and others (38%) had variable T1 and T2 signals due to intratumor hemorrhage (17). The author attributed the image findings to the melanin content based on correlation studies with histopathology. However, in a study involving 13 patients of intracranial melanoma, Woodruff et al attributed the imaging findings principally to hemorrhage with minor contribution from free radicals in melanin (27). MRI of the complete neuroaxis is recommended in all cases of CNS melanomas.

Treatment

Given the rarity of this tumor, treatment of choice is unclear but a combined modality treatment comprising surgery, radiation therapy and chemotherapy should be preferred (1, 18). The initial 5 patients reported till early 1970s did not receive any treatment and the tumor was mostly diagnosed at autopsy. Meningeal dissemination was noted uniformly in this cohort of 5 patients. Interestingly, one of these 5 patients underwent exploratory craniotomy but the primary lesion was not found (11).

Surgery is technically challenging in primary pineal melanoma due to complexity of the anatomical location of the tumor and frequent leptomeningeal dissemination. Also, it is difficult to obtain a pre-operative diagnosis of this rare tumor solely on the basis of radiology. Whenever feasible, maximal safe surgery should be attempted. Radiation therapy is an important component of the treatment arsenal and can be considered in a radical, post-operative or palliative setting. Chemotherapy also has been tried in this rare tumor with temozolomide being the most attractive option due to its proven efficacy in malignant melanoma, favorable toxicity profile and ease of administration.

Pattern of Recurrence

Primary pineal melanoma recurs intracranially. Leptomeningeal dissemination and ventricular ependymal spread are frequent causes of treatment failure in this group of tumor (15, 18).

Treatment Outcome and Prognostic Issues

As with metastatic intracranial melanoma, primary CNS melanoma carries a dismal prognosis. With aggressive intervention, patients with primary CNS melanoma survive on average 5 months. In case of primary pineal melanoma, overall survival varies from 4 to 280 weeks with 7 out of 17 patients surviving 1 year and beyond (Table I). The important determinants of long-term survival are degree of differentiation of tumor and leptomeningeal dissemination (4 &18).

RESULT ANALYSIS

Table I present a summary of the previous case reports of primary pineal malignant melanoma including our patient (1-4, 6, 8, 11, 13, 18, 19, 21-23, 26, 28). Table II highlights the therapeutic options and clinical outcome in this rare tumor.

The median age at presentation in patients with primary pineal melanoma is 50 years (range 20 -77 years). There is no sex predilection (male: female= 8:9). Median duration of symptoms before diagnosis is 6 weeks (range 1-40 weeks). Common symptoms include headache (58.8%), personality changes (41.2%), gait disturbance (35.3%), Parinaud's syndrome (29.4%), vomiting (23.5%), and motor impairment (11.8%).

Out of 17 patients of primary pineal melanoma, CT scan and MRI of brain were done in 9 and 10 patients respectively.

CT brain uniformly showed a hyperdense pineal mass with calcification and post-contrast enhancement in 3 patients each. MRI brain showed a melanotic pattern in a large majority of patients (9/10). Post-contrast enhancement and leptomeningeal involvement (at presentation) were noted in 9 and 3 patients respectively.

Since 1990s, out of 9 patients with primary pineal melanoma, results of CSF cytology are available in 6 patients out of whom 4 show the presence of atypical cells (1, 18).

Only 5 out of 17 patients (29.4%) underwent surgery. Radiation therapy was given in 8 out of 17 patients (47.1%). Radical radiation was used in 4 patients (2-4, 18) and postoperative radiation was used in another 4 (1,21, 22). Systemic chemotherapy has been used in only 4 out of 17 (23.5%) patients of primary pineal melanoma with mixed response.

Leptomeningeal dissemination and ventricular ependymal spread were noted in 12 (70.6%) and 6 (35.3%) patients respectively. 4 out of 17 patients (23.5%) had features of tectal invasion by tumor. In case of primary pineal melanoma, median overall survival is 56 weeks with 7 out of 17 patients surviving 1 year and beyond (Figure 1).

CLINICAL REPORT

History: A 45-year-old woman presented with complaints of headache, recurrent vomiting, altered sensorium and blurring of vision for the last 2 weeks. Her headache increased in severity at night and early in the morning and was not relieved by non-steroidal anti-inflammatory drugs.

Examination: On neurological examination, altered sensorium, superior gaze palsy and positive cerebellar signs were noted. There was no sensorimotor deficit and sphincter control was normal. A detailed skin and ophthalmic examination did not reveal any cutaneous or ocular melanotic lesion. CSF cytology did not reveal any atypical cell.

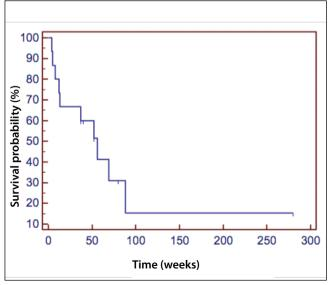

Figure 1: Overall survival.

Survival (wks)	13	12	4	ω	37	56	Ŋ	Ч И	>52
Metastasis/ tumor extension	Pia-arachnoid	Meninges	Pia-arachnoid, third & lateral ventricle	Pia-arachnoid, ependyma & ventricle	Meninges	Meninges- ventricles	Meninges, tectal invasion, ventricles	Tectal invasion	Ventricle Ependyma
Treatment	None	None	None	None	None	Radiation	VP shunt, Evacuation of hematoma, Biopsy	Biopsy	Resection Radiation
MRI	None	None	None	None	None	None	None	Small mass in the region of superior colliculus, isointense, with focal central hypointensity on T1, isointense on T2.	Pineal mass with stellate-shaped hyperintensity on T1. On T2, it was heterogenous. Tumor and ventricular rim enhancement on post-contrastT1
CT	None	None	None	None	None	None	None	Small, noncalcified, heterogenously enhancing lesion posterior to third ventricle	None
Symptoms	Headache, paralysis, aphasia	Parinaud's, headache, diplopia	Headache	Headache, vomiting, coma	Left sided weakness, changes in character	Parinaud's, gait disturbance,memory impairment	Gait disturbance, poor memory	Headache, vomiting, papilledema	Gait disturbance, lethargy, diplopia, retraction nystagmus
Time to Sex diagnosis (wks)	c	œ	2	ω	32	40	-	7	4
Sex	ш	Σ	Σ	ш	Σ	Σ	ш	Σ	Σ
Age (yrs)	32	31	49	68	43	56	77	59	60
Series [Year] (Ref)	Ogle [1899] (19)	Stoerk et al. [1904] (23)	Foot & Zeek [1931] (11)	Gibson et al. [1957] (13)	Enriquez et al. [1973] (8)	Arlant et al. [1977] (2)	Carlson et al. [1987] (6)	Weindling et al. [1988] (26)	Rubino et al. [1993] (21)

Table I: Compendium of 17 Cases of Primary Pineal Melanoma

	>280	iges stated	us, iilateral 88 s, id	id on >37 e olia	ion 69
	None	Leptomeninges	Right hippocampus, ependyma, ventricles, bilateral frontal lobes, subarachnoid space.	Subarachnoid dissemination involving the cerebellar folia	Tectal invasion Leptomeninges
	Resection Chemotherapy	Biopsy	Resection Radiation	Biopsy VP shunt Radiation Chemotherapy	Radiation
	Moderately high intensity signal with some low intensity portions on T1. Heterogenous intensity on T2. Homogeneous pos- contrast enhancement.	Pineal mass hyperintense on T1 with post contrast enhancement, diffuse leptomeningeal involvement	Hyperintense on T1 and hypointense on T2. Ambiguous enhancement.	Hyperintense on T1 and hypo- to isointense on T2, homogeneous enhancement, subarachnoid dissemination involving the cerebellar folia	Hyperintense on T1, isointense to white matter on T2 and very little
	Well-demarcated heterogeneous high-density mass with homogeneous enhancement	Pineal mass	High-density mass in the pineal region with homogeneous enhancement	Hyperdense mass in the pineal region extending into the posterior 3rd ventricle with calcification	Mass lesion in the pineal region involving the tectum, heterogenous,
	Headache, Parinaud's	Symptoms of raised intracranial tension, dysarthria, left homonymous quadrantanopsia	Poor memory	Headache cervical pain	Headache, gait unsteadiness, diplopia, memory change
	Ν	12	16	m	Not stated
	щ	Σ	щ	щ	щ
	53	49	50	20	73
Table I: Cont.	Yamane et al. [1994] (28)	Mitchell et al. [1998]	Suzuki et al. [2001] (22)	Bookland et al. [2007] (4)	Barron Jane et al. [2007]

Table I: Cont.									
Martin-Blondel et al. [2009] (18)	44	Σ	24	Seizures mental slowness unsteady gait	Calcified pineal mass	Pineal mass hyperintense on T1, isointense on T2, diffuse leptomeningeal involvement, intense homogenous contrast enhancement	Chemotherapy Radiation	Leptomeninges	52
Arantes et al. [2011] (1)	54	ш	16	Gait disturbance, memory change, lethargy, sphincter incontinence	Hyperdense mass in the pineal region	Hyperintensel on T1 and heterogenous signal on T2, very little enhancement	Endoscopic biopsy Resection,Radiation Chemotherapy Ventricular drainage	None	>80
Present report [2012]	45	ш	7	Headache, vomiting, altered sensorium, parinaud's	None	Pineal mass hyperintense on T1 and hypointense on T2, intense post contrast enhancement	Resection Radiation	Tectal invasion	>40
M: male, F: female, VP: ventriculoperitoneal.	• ventricu	uloperitc	neal.						

Imaging: Gadolinium-enhanced MRI of brain showed a 2x1.6x1.7 cm well demarcated lesion in pineal region- hyper intense on T1W images and hypo intense on T2W images with intense post contrast enhancement causing obstructive hydrocephalus (Figure 2 A-C).

Surgery: She underwent suboccipital craniotomy and tumor decompression by infratentorial, supracerebellar approach with VP shunt placement. Intraoperative findings included a well-defined, blackish, moderately vascular, firm, nonsuckable tumor in the pineal region with nice plane of cleavage. The postoperative course was uneventful.

Histopathology: Postoperative histopathology revealed an infiltrative neoplasm arranged in irregular nests of closely packed malignant cells with prominent nucleoli, some of which contained intracytoplasmic melanin pigment and frequent mitotic figures. Immunohistochemistry showed the tumor cells to be positive for HMB-45 and S-100 and negative for EMA, GFAP and chromogranin. Based on the morphological and immunohistochemical features, a diagnosis of primary pineal melanoma was suggested (Figure 3A-D).

Postoperative treatment: In view of the malignant histology, she was referred for adjuvant radiotherapy. Radiation therapy 59.4 Gy / 33 fractions / 6½ weeks (at 1.8 Gy per fraction) was delivered to the tumor bed by 3 dimensional conformal technique (3D-CRT) by 3 fields [left anterior oblique, right anterior oblique and superior vertex] with six MV photons. She tolerated radiotherapy well with no unplanned treatment break.

Follow-up: 2 months after completion of radiation therapy, the patient was asymptomatic. MRI brain showed no evidence of residuum or recurrence (Figure 2D). At last follow-up, the patient is disease free 40 weeks after diagnosis.

DISCUSSION

Primary pineal malignant melanoma is a rarity and the our patient is the first reported case from the Indian subcontinent. Considering the rarity of this tumor, there is no established protocol for its management. Previously published case reports suggest that this group of tumor can be managed by a judicious combination of surgery, radiotherapy and chemotherapy.

Surgical Policy

Surgery is technically challenging in primary pineal melanoma due to intricate tumor topography and frequent leptomeningeal dissemination. Only 5 out of 17 patients (29.4%) underwent surgery (1, 21, 22, 28). All of these 5 patients underwent subtotal resection. Proximity of the tumor to great cerebral vein of Galen precluded a complete resection in majority of cases. Whenever feasible, maximal safe resection should be attempted. A shunt should be placed beforehand in case of hydrocephalus.

Radiotherapy Policy

Radiation therapy is an important component of the

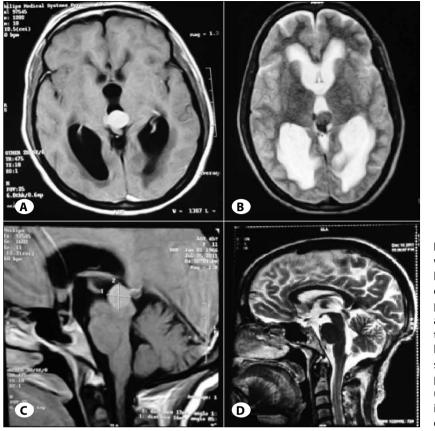

Figure 2: Preoperative MRI brain with **A**) T1weighted axial image showing hyperintense lesion in the region of pineal gland with obstructive hydrocephalus and intense post-contrast enhancement, **B**) T2-weighted axial image showing hypointense lesion in the region of pineal gland with obstructive hydrocephalus, **C**) T1-weighted sagittal image showing hyperintense mass in the region of pineal gland compressing the tectum. Followup MRI brain with **D**) T2-weighted sagittal image showing no evidence of residual lesion or recurrence.

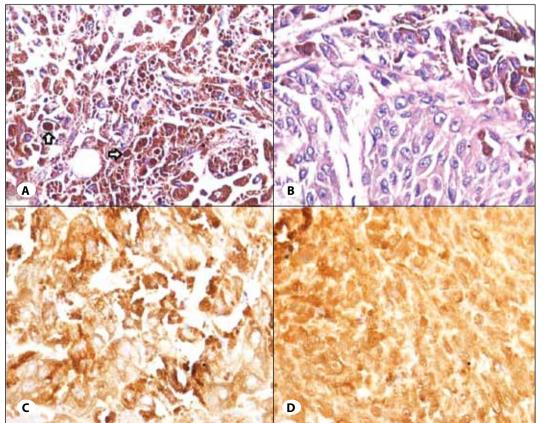

Figure 3: A,B) Highpower (x400) histologic section (hematoxylineosin stain) shows an infiltrative neoplasm arranged in irregular nests of closely packed malignant cells, some of which contain intracytoplasmic melanin pigment (arrows) and frequent mitotic figures, **C)** High-power view (x400) shows strong immunoreactivity (brown-appearing areas) with the antibody HMB-45, which is the most specific marker for melanoma. These cells are melanocytes. **D)** The S–100 marker also shows marked positive staining of the tumor cells (nuclear staining).

Treatment modality	Number of patients	% of patients	Leptomeningeal dissemination	Death
None	5	29.4	5	5
Biopsy ±shunt	3	17.6	2	1
Resection + radiation	3	17.6	1	1
Resection + chemotherapy	1	5.9	0	0
Resection + radiation + chemotherapy	1	5.9	0	0
Radical radiation	2	11.8	2	2
Radiation +chemotherapy	2	11.8	2	1

Table II: Therapeutic Options & Outcome

therapeutic armamentarium in this rare tumor. Radiotherapy was delivered in 8 out of 17 patients (47.1%). Radiotherapy target volume encompasses the entire neuraxis in craniospinal irradiation, whole brain in whole brain radiation, and the tumor bed (pineal region) in local radiation. Rampant leptomeningeal dissemination often mandates whole brain radiation but local radiation to pineal region may be considered in localized tumor without meningeal spread. Tumor control dose varies from 50-60 Gray (Gy) in this rare tumor.

Radical radiation alone (60 Gy / 30 fractions / 6 weeks - 18 MV photons) resulted in prolonged survival of 56 weeks in a 73-year-old lady with primary pineal melanoma (3). Bookland et al. used gamma knife radiosurgery for stereotactic radiation to the pineal tumor followed by whole brain radiation and adjuvant temozolomide in a 20-year-old lady with primary pineal melanoma with leptomeningeal dissemination leading to clinical and radiological disease stabilization for 37 weeks (4). Martin-Blondel et al. used whole brain radiation in a 44-year-old gentleman with primary pineal melanoma with leptomeningeal dissemination in the face of disease progression after 3 cycles of temozolomide leading to overall survival of 52 weeks (18). Post-operative whole brain radiation has been used in most patients undergoing resection (21, 22). Arantes and associates have used post-operative craniospinal irradiation (36 Gy / 20 fractions / 4 weeks to neuraxis followed by pineal boost 14 Gy / 7 fractions / 1.5 weeks) and adjuvant temozolomide in a 54-year-old lady leading to impressive overall survival of 80 weeks (1). Our patient received postoperative radiation 59.4 Gy / 33 fractions / 6 1/2 weeks by the 3DCRT technique after tumor decompression and is disease free 40 weeks after diagnosis. We refrained from using whole brain radiation in the illustrative case due to localized nature of the tumor without any evidence of leptomeningeal dissemination.

Chemotherapy Policy

Systemic chemotherapy has been used in only 4 out of 17 (23.5%) patients of primary pineal melanoma with variable response. The most commonly used chemotherapy regimen is single agent temozolomide – 2 in the adjuvant setting (1, 4)

and 1 in the neoadjuvant setting (18). Three cycles of monthly regimen of single agent temozolomide in the neoadjuvant setting led to clinical and radiological disease progression in a 44-year-old gentleman as reported by Martin-Blondel et al (18). In a report from Japan, Yamane et al used multiagent chemotherapy regimen containing dacarbazine, nimustine (ACNU), vincristine and interferon leading to dramatic tumor shrinkage and recurrence-free survival in excess of 4 years (28). There may be a potential benefit of intrathecal recombinant interleukin-2 (rIL-2) in patients of CNS melanoma with leptomeningeal involvement (10). Given the rarity of the tumor and the limited use of chemotherapy in this tumor, the role of chemotherapy in primary management is unclear. Taking a cue from other sites of melanoma, chemotherapy with or without immunotherapy may be reserved for metastatic or recurrent disease. In the illustrative case the use of chemotherapy has been deferred until recurrence.

CONCLUSION

Primary pineal melanoma is an exceedingly rare tumor with only 16 cases reported in available literature. We have reported the first case of this rare tumor from the Indian subcontinent. Given the rarity of the tumor and heterogeneity of management in the available reports, treatment of choice is largely undefined. Combined modality therapy comprising maximal safe surgery and post-operative radiation should be preferred in patients with localized lesion without leptomeningeal dissemination. Taking a cue from other subsites of melanoma, chemotherapy perhaps can be deferred until recurrence. Prognosis in this group of tumor is however far from encouraging with leptomeningeal dissemination being the most important determinant of treatment outcome.

REFERENCES

- Arantes M, Castro AF, Romao H, Meireles P, Garcia R, Honavar M, Vaz AR, Resende M: Primary pineal malignant melanoma: Case report and literature review. Clin Neurol Neurosurg 11:59-64, 2011
- 2. Arlant PA, Grunnet ML, Heilbrun MP: Primary malignant melanoma of the pineal region. Surg Neurol 7: 121–123, 1977

- 3. Barron J, Morris-Larkin C, Finch T, Maroun F, Hache N, Yousef GM : Long survival of primary pineal melanoma with radiation treatment only. Can J Neurol Sci 34:251-253, 2007
- Bookland M, Anderson WS, Biser-Rohrbaugh A, Jallo GI: Primary pineal malignant melanoma. Pediatric Neurosurg 43: 303-308, 2007
- Brat DJ, Giannini C, Scheithauer BW, Burger PC: Primary melanotic neoplasms of the central nervous system. Am J Surg Pathol 23: 745-754, 1999
- Carlson BR, Glick AD, Cushman AR: Primary malignant melanoma of the pineal region. J Tenn Med Assn 80: 597–599, 1987
- Edwards MS, Hudgins RJ, Wilson CB, Levin VA, Wara WM: Pineal region tumors in children. J Neurosurg 68: 689-697, 1988
- 8. Enriquez R, Egbert B, Bullock J: Primary malignant melanoma of the pineal region. Arch Pathol 95: 392–395, 1973
- 9. Escott E: A variety of appearances of malignant melanoma in the head: A review. Radiographics 21:625-639, 2001
- Fathallah-Shaykh HM, Zimmerman C, Morgan H, Rushing E, Schold SC Jr, Unwin DH: Response of primary leptomeningeal melanoma to intrathecal recombinant interleukin-2. A case report. Cancer 77: 1544-1550, 1996
- 11. Foot NC, Zeek P: Two cases of melanoma of the meninges with autopsy. Am J Pathol 7:605-617, 1931
- Gaillard F, Jones J: Masses of the pineal region: Clinical presentation and radiographic features. Postgrad Med J 86: 597-607, 2010
- 13. Gibson JD, Burrows D, Weir WP: Primary melanoma of the meninges. J Pathol Bacteriol 74:419-438, 1957
- Hayward RD: Malignant melanoma and the central nervous system. A guide for classification based on clinical findings. J Neurol Neurosurg Psychiatry 39:526-530, 1976
- 15. Hirato J, Nakazato Y: Pathology of pineal tumors. J Neurooncol 54:239-249, 2001
- lizuka H, Nakamura T, Kurauchi M: Primary intracranial melanoma-case report. Neurol Med Chir (Tokyo) 30: 698-702, 1990

- Isiklar I, Leeds NE, Fuller GN, Kumar AJ: Intracranial metastatic melanoma: Correlation between MR imaging characteristics and melanin content. Am J Roentgenol 165: 1503-1512, 1995
- Martin-Blondel G, Rousseau A, Boch AL, Cacoub P, Sene D: Primary pineal melanoma with leptomeningeal spreading: Case report and review of literature. Clin Neuropathol 28:387-394, 2009
- 19. Ogle C: Diseases, etc., of the nervous system. Pathol Soc Lond Trans 50:1-29, 1899
- 20. Pappenheim E, Bhattacharji SK: Primary melanoma of the central nervous system. Arch Neurol 7: 101-113, 1962
- 21. Rubino GJ, King WA, Quinn B, Marroquin CE, Verity MA: Primary pineal melanoma: Case report. Neurosurgery. 33:511-515, 1993
- 22. Suzuki T, Yasumoto Y, Kumami K, Matsumura K, Kumami M, Mochizuki M, Suzuki H, Kojima H: Primary pineal melanocytic tumor. Case report. J Neurosurg 94:523-527, 2001
- 23. Stoerk O: Melano-sarkomatosis piae matris. Weiner Klin Wochenschr17: 184–189, 1904
- 24. Tosaka M, Tamura M, Oriuchi N, Horikoshi M, Joshita T, Sugawara K, Kobayashi S, Kohga H, Yoshida T, Sasaki T: Cerebrospinal fluid immunohistochemical analysis and neuroimaging in the diagnosis of leptomeningeal melanoma. J Neurosurg 94:528-532, 2001
- 25. Vollrath L: The pineal organ. Handbuch der mikroskopischen Anatomie des Menschen, vol 6, part 7. New York: Springer-Verlag, 1981
- 26. Weindling SM, Press GA, Hesselink JR: MR characteristics of a primary melanoma of the quadrigeminal plate. Am J Neuroradiol 9: 214–215, 1988
- 27. Woodruff WW Jr, Djang WT, Mc Lendon RE, Heinz ER, Voorhees DR: Intracerebral malignant melanoma: High-field-strength MR imaging. Radiology 165:209-213, 1987
- 28. Yamane K, Shima T, Okada Y, Nishida M, Okita S, Hatayama T, Nishida T: Primary pineal melanoma with long-term survival: Case report. Surg Neurol 42:433-437, 1994