Intracranial Subfrontal Schwannoma: Case Report

İntrakraniyal Subfrontal Schwannom: Olgu Sunumu

ABSTRACT

Intracranial schwannomas most frequently arise from the vestibular portion of the VIIIth cranial nerve. Schwannomas arising from other cranial nerves are rare. Subfrontal schwannoma is extremely rare. We report a case of a subfrontal schwannoma and review the related literature.

KEY WORDS: Schwannoma, subfrontal tumour

ÖZ

İntrakranial schwannomalar çoğunlukla VIII. kranial sinirin vestibüler bölümünden kaynaklanır. Diğer kranial sinirlerden çıkan schwannomalara ender rastlanır. Subfrontal schwannomalar oldukça nadir görülür. Bu makalede literatürü gözden geçirerek alışılmadık yerleşimli bir subfrontal schwannoma olgusunu sunuyoruz..

ANAHTAR SÖZCÜKLER: Schwannoma, subfrontal tümör

Yavuz ERDEM¹
M. Akif BAYAR¹
Koray ÖZTÜRK¹
Muzaffer ÇAYDERE²

1 Department of Neurosurgery and Pathology² Ministry of Health Ankara Hospital, Ankara, Turkey

Received: 11.06.2003 Accepted: 26.10.2004

Correspondence address:

Yavuz ERDEM

Ankara Eğitim ve Araştırma Hastanesi Nöroşirurji Kliniği, Ulucanlar

Ankara, Turkey

Phone: +90 312 363 33 30 Fax : +90 312 311 39 58

INTRODUCTION

Up to 10% of all intracranial tumours are schwannomas that arise from the VIIIth cranial nerve and involvement of the Vth, IXth, Xth and VIIth cranial nerves in descending order may also occur rarely (6, 8, 9). On rare occasions, these tumours arise within the cerebral parenchyma without any apparent connection to the peripheral nervous system (2, 4, 5, 9, 12, 14, 15-19). A case of a subfrontal schwannoma in a 24-year-old female is reported and the possible origin of schwannomas in this unusual location is discussed.

CASE REPORT

A 24-year-old female presented with a one-year history of progressive headaches, lethargy, and loss of concentration. The patient experienced decreased vision in her right eye six months before admission. There was no neurological deficit except a right temporal field defect in the right eye. Papilledema was present on both sides. The examination of other cranial nerves revealed normal findings. Motor and sensory examinations were also normal. A large, homogenous, extra-axial mass (6x5x5 cm) was documented at the floor of the anterior cranial fossa by gadolinium-enhanced magnetic resonance imaging (MRI) (Figure 1 A, B). The tumour showed extension into the frontal lobes, but appeared distinct from the brain. Neither peritumoural edema nor evidence of a dural tail was present. The patient was operated with a preoperative diagnosis of an olfactory groove meningioma. After bicoronal craniotomy, we cut the sagittal sinus and falx in order to relax both frontal lobes. The frontal lobes were elevated and the large, firm, extra-axial mass observed. The tumour was totally removed (Figure 2) A, B). An attachment to the dura or olfactory nerves was not noted. Histological examination revealed schwannoma (Figure 3 A, B). The patient had on uneventful postoperative course and was discharged home on the tenth post-operative day. On follow-up examination 3 months after the operation there were no complaints and no neurological deficit.

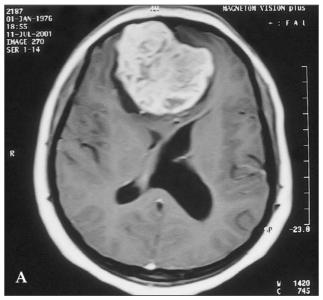

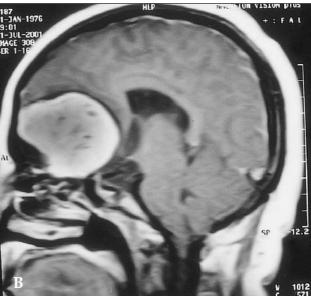

Figure 1 A, B: Axial and sagittal T1-weighted MRI. Gadolinium-enhanced image revealing a homogenously enhancing extra-axial lesion located subfrontally in the anterior cranial fossa.

DISCUSSION

Schwannomas may arise peripherally or intraspinally and are tumours of schwann cells. Schwannomas may therefore arise anywhere that a nerve has a schwann cell sheath (6, 8). The tumour may also originate from the intracranial nerves. The most frequent sites for intracranial schwannomas are the VIIIth cranial nerve followed by the trigeminal nerve (7-9, 15). On very rare cases, schwannomas may be observed in the cerebral parenchyma without connection to the peripheral nervous system (2, 4, 5, 9, 12, 14, 15-19).

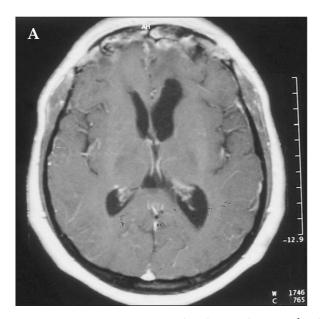

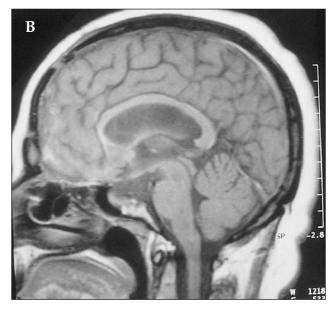

Figure 2 A, B: Post-operative axial and sagittal T1-weighted MRI

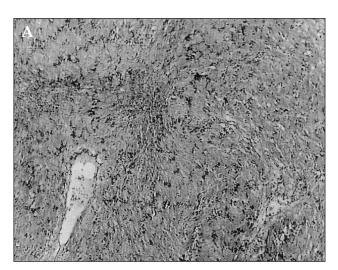

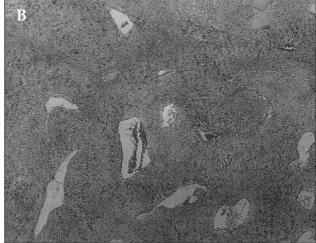

Figure 3: A: Photomicrograph showing the typical Antoni type A pattern of a schwannoma (HE x 100), **B:** photomicrograph of tumour showing positive immunohistochemical staining for S-100 protein (x 100)

Schwannomas might be indistinguishable from meningiomas with routine hematoxylin and eosin stains. These specimens should be examined using immunohistochemistry to make a correct diagnosis (9, 10)

Subfrontal schwannomas are very uncommon tumours. About 17 cases of subfrontal schwannomas have been described (2, 9, 11, 16-19). The origin of these tumours is a matter of debate. Schwann cells exit within the perivascular nerve plexuses around large arteries in the subarachnoid spaces (1, 3).

However, schwann cells are clearly present in adrenergic nerve fibers innervating cerebral arterioles (13, 14). The anterior ethmoidal nerve and the meningial branch of the trigeminal nerve are suggested origins. The olfactory nerves are encased by glial cells and cannot give rise to schwannomas (3). Tumour invasion of dura and the olfactory nerve was not present in our case. The cribriform plate and the orbital plate of the frontal bone were intact. There was no connection with any structure. Finally, the site of origin of the subfrontal schwannoma is unclear.

REFERENCES

- Adelman LS, Aronson SM: Intramedullary nerve fiber and Schwann cell proliferation within the spinal cord (schwannosis). Neurology 22; 726-731, 1972
- 2. Auer KN, Budny J, Drake CG, Ball MJ: Frontal lobe perivascular schwannoma. J Neurosurg; 56; 154-157,1982
- 3. Batsakis JG: Tumors of the Peripheral Nervous System. Baltimore, William-Wilkins, ed 2, 1979: pp 313-333
- Casadei GP, Kamori T, Scheithauer BW, Miller GM, Parisi JE, Kelly PJ: Intracranial parenchymal schwannoma. A clinicopathological and neuroimaging study of nine cases. J Neurosurg 79; 217-222, 1993
- Ezura M, Ikeda H, Ogawa A, Yoshimoto T: Intracerebral schwannoma: Case report. Neurosurgery 30; 97-100, 1992
- Flickinger JC, Lunsford LD, Coffey RJ: Radiosurgery of acoustic neurinomas. Cancer 67; 345-353, 1991
- 7. Ghatak NR, Norwood CW, Dawis CH: Intracerebral schwannoma. Surg Neurol 3; 45-47, 1975
- Horner SG, Ebersold MJ: Management of acoustic neuromas, 1978-1983. J Neurosurg 63; 175-181, 1985
- Huang PP, Zagzag D, Benjamin V: Intracranial schwannoma presenting as a subfrontal tumor: Case report. Neurosurgery 40; 194-197, 1997

- Louw D, Sutherland G, Halliday W, Kanfuraun J: Meningioma mimicking cerebral schwannoma. J Neurosurg 73; 715-719, 1990
- Mauro A, Sciolla R, Sicuro L, Pozio R: Solitary neurinoma of the anterior cranial fossa. Case report. J Neurosurg Sci 27; 45-49, 1983
- 12. Montgomery WW, Shugar MA, Readon EJ: Management of paranasal sinus schwannomas. Ann Otol 91; 65-69, 1982
- Nelson E, Rennes M. Innervation of intracranial arteries: Brain 93; 475-490, 1970
- 14. Russell DS, Rubinstein LJ: Pathology of Tumors of the Nervous System, ed 5. Baltimore: Williams-Wilkins, 1989: p 773,
- Tsai YD, Lui CC, Eng HL, Liang CL, Chen HJ: Intracranial subfrontal schwannoma. Acta Neurochir 143; 313-314, 2001
- Urlich J, Levy A, Pfister C: Schwannoma of the olfactory groove. Acta Neurochir 40; 315-321, 1978
- 17. Vassilouthis J, Richardson EA: Subfrontal schwannoma. Report of a case. Acta Neurochir 53; 259-266, 1980
- 18. Viale ES, Pau A, Turtan S: Olfactory groove neurinomas. J Neurosurg Sci 17; 193-196, 1973
- Zovickian J, Barba D, Alksne JF: Intranasal schwannoma with extension into the intracranial compartment. Case report. Neurosurgery 19; 813-815, 1986