

Original Investigation

DOI: 10.5137/1019-5149.JTN.35393-21.2



Received: 31.05.2021 Accepted: 29.06.2021

Published Online: 17.12.2021

# **Development of the Geniculate Ganglion in Human Fetuses**

Oykut DAGTEKIN<sup>1</sup>, Orhan BEGER<sup>2</sup>, Pourya TAGHIPOUR<sup>3</sup>, Ahmet DAGTEKIN<sup>4</sup>, Alev BOBUS ORS<sup>5</sup>, Yusuf VAYISOGLU<sup>6</sup>, Derya Umit TALAS<sup>6</sup>

<sup>1</sup>Mersin City Hospital, Department of Histology and Embryology, Mersin, Turkey
 <sup>2</sup>Gaziantep University Faculty of Medicine, Department of Anatomy, Gaziantep, Turkey
 <sup>3</sup>Mersin University Faculty of Medicine, Mersin, Turkey
 <sup>4</sup>Mersin University Faculty of Medicine, Department of Neurosurgery, Mersin, Turkey
 <sup>5</sup>Mersin University, Faculty of Medicine, Department of Anatomy, Mersin, Turkey
 <sup>6</sup>Mersin University Faculty of Medicine, Department of Otorhinolaryngology, Mersin, Turkey

Corresponding author: Ahmet DAGTEKIN 🗵 dagtekin69@yahoo.com

#### ABSTRACT

AIM: To present the quantitative development of the geniculate ganglion (GG) in foetal cadavers.

**MATERIAL and METHODS:** This study focused on 60 temporal bones of 30 (15 female and 15 male) foetuses aged 18–30 weeks of gestation (mean age,  $22.83 \pm 3.49$  weeks) to measure the length, width and area of the GG.

**RESULTS:** According to gestational weeks and months, the ganglion length  $(1.21 \pm 0.41 \text{ mm})$ , width  $(1.03 \pm 0.28 \text{ mm})$  and area  $(1.24 \pm 0.61 \text{ mm}^2)$  did not change. In terms of sexes or sides, ganglion dimensions were not significantly different. Positive correlation was found between the length and width (p=0.033, r=0.276), between the length and area (p<0.001, r=0.762) and between the width and area (p<0.001, r=0.622). Linear functions were calculated for the ganglion area (y=0.355 + 0.039 × weeks), length (y=0.636 + 0.025 × weeks) and width (y=0.634 + 0.017 × weeks).

**CONCLUSION:** The ganglion size did not change in foetal cadavers aged 18–30 weeks of gestation. This finding may be important for anatomists and embryologists in performing morphometric studies and understanding the development of the GG and for neurootologists and neurosurgeons in achieving greater success in skull base surgeries.

KEYWORDS: Dissection, Facial Nerve, Foetuses, Geniculate Ganglion

## INTRODUCTION

The geniculate ganglion (GG; also called the perigeniculate area or first genu) is divided into the anterior portion (which hosts cell bodies of taste fibres of the chorda tympani and greater superficial petrosal nerve and preganglionic secretory fibres for the pterygopalatine ganglion) and the posterior portion (which consists of the facial nerve motor fibres) (9,13). The morphology of the ganglion (its diameter and dehiscence) attracts attention of researchers for some reasons: firstly, as a reference point to attain the internal auditory canal through the middle cranial fossa approach (11) and, secondly, as a risk area for

iatrogenic facial nerve injury during treatment of associated pathological entities such as tumours or arachnoid cysts via the middle cranial fossa, translabyrinthine or transmastoid approach (8,11,14,16,17,19). In this context, some authors have proposed further anatomical investigations on the GG in different populations (e.g. foetal, paediatric or adult subjects such as patients or cadavers) to comprehend alterations in the GG anatomy throughout life (3).

The complex procedure of the ossification of the ganglion fossa starts at the early weeks of gestation (13). In the  $15^{th}$  week, the epitympanum ensures the continuity of the tympanic cavity with the middle cranial fossa. At the top of

 Oykut DAGTEKIN
 © : 0000-0001-5060-9330

 Orhan BEGER
 © : 0000-0002-4932-8758

 Pourya TAGHIPOUR
 © : 0000-0002-3442-4069

Ahmet DAGTEKIN (0:0000-0001-7368-6937 Alev BOBUS ORS (0:0000-0003-4026-5460 Yusuf VAYISOGLU (0:0000-0002-7132-1317 the anterior epitympanum, the ganglion extends to the dura mater along with its vessels. In the 20th week, osseous plates begin to appear within the temporal bone periosteum (its squamous and petrous portions) throughout the floor of the middle cranial fossa, and in the later weeks, these plates approach each other. At around in the 35<sup>th</sup> week, a bony laver formed under the inferior surface of the ganglion (i.e. the floor of its fossa) by the fusion of the medial and lateral osseous plates separates the epitympanum from the GG. However, the superior surface of the ganglion is still directly connected to the dura mater. As the dehiscence in this area is mostly present at birth, the ossification process of the roof of the ganglion fossa proceeds until childhood. Nevertheless, facial hiatus, a type of dehiscence, does not ossify at all during life. In the same foetus, the ossification pattern in the right differs from that in the left (10). We thought that an expanded algebraic examination focusing on foetal subjects might help researchers find asymmetry in the GG size. In this regard, this foetal cadaveric study aimed to show changes in ganglion development.

## MATERIAL and METHODS

#### **Selection of Study Population**

This foetal examination was carried out in the laboratory of Anatomy Department of Medical Faculty of University, after ethical confirmation was obtained from the Clinical Research Ethics Committee of the University (dated 19.02.2020, no. 020/133). This study included 60 temporal bones of 30 (15 female and 15 male) formalin-fixed (10%) foetuses (mean age, 22.83  $\pm$  3.49 weeks; range 18–30 weeks) (Table I). Beger et al. compared different cadaver-embalming methods including formalin fixation and explained that this technique did not result in significant reduction of plasticity in tissue content; therefore, its effect on the tissue was underestimated during our examination (4). On account of scarce data (e.g. cause of death) related to the study population, exclusion criteria were determined as follows: a) foetuses with any visible malformations (polydactyly, meningomyelocele, CHARGE syndrome, cleft palate and/or lip, syndactyly, etc.), b) foetuses with a dissected skull base (especially the temporal bone) and c) foetuses of unknown age and sex (5,6,20).

#### Morphometric Parameters and Measurement Technique

The senior otologist (DUT) of the study team dissected the structures to expose the ganglion under a surgical microscope (Carl Zeiss f170, Carl Zeiss Meditec AG, Germany). Afterwards, the ganglion was photographed with a millimetre scale in the same position/distance using the microscope camera (Nikon d3300 digital camera, Nikon, Tokyo, Japan). The length, width and area of the ganglion were measured according to methods presented in previous studies (10,12) (Figure 1A, B). For this purpose, images of the ganglion were transferred to a digital image analysis software (Rasband WS, Image J, US National Institutes of Health, Bethesda, MD, USA, https://image j.nih.

Gestat	ional Age	- Foot Longth -	Gen	der, n			Parameters	
Months	Weeks	Foot Length ⁻ (mm)	Male	Female	Number of sides	Length (mm)	Width (mm)	Area (mm²)
V	18	25.23 ± 0.21	2	1	6	0.95 ± 0.30	0.94 ± 0.30	0.87 ± 0.58
	19	27.48 ± 0.68	1	2	6	$1.24 \pm 0.40$	0.94 ± 0.25	1.30 ± 0.51
	20	30.11 ± 0.94	1	2	6	1.33 ± 0.38	$0.79 \pm 0.06$	1.14 ± 0.29
VI	21	32.86 ± 0.49	1	2	6	1.14 ± 0.24	1.12 ± 0.11	1.03 ± 0.50
	22	34.96 ± 0.86	3	1	8	1.17 ± 0.46	1.15 ± 0.40	1.32 ± 0.6 <sup>2</sup>
	23	38.51 ± 1.40	0	3	6	1.06 ± 0.23	1.08 ± 0.43	1.21 ± 0.68
	24	41.44 ± 0.84	1	1	4	1.36 ± 0.42	0.97 ± 0.24	1.26 ± 0.24
VII	25	42.12 ± 0.32	1	0	2	1.50 ± 0.40	0.85 ± 0.09	1.31 ± 0.29
	26	45.78 ± 3.07	2	1	6	1.25 ± 0.61	1.13 ± 0.33	1.57 ± 1.16
	27	49.81 ± 0.73	1	0	2	0.82 ± 0.06	0.96 ± 0.07	0.78 ± 0.10
	28	51.90 ± 0.33	0	1	2	1.33 ± 0.48	1.00 ± 0.32	1.33 ± 0.77
VIII	29	53.05 ± 0.44	2	0	4	1.40 ± 0.57	1.23 ± 0.15	1.65 ± 0.76
	30	54.44 ± 1.98	0	1	2	1.71 ± 0.45	1.06 ± 0.14	1.33 ± 0.09
All	22.83 ± 3.49	37.47 ± 8.84	15	15	60	1.21 ± 0.41	1.03 ± 0.28	$1.24 \pm 0.6^{-1}$
р						0.509	0.511	0.814

gov/ij/, 1997–2018). Measurements were performed once by two independent investigators (OB and PT). Foot lengths were measured with a digital calliper (0.01-mm precision, Mahr, 16 ER, Göttingen, Germany) for prediction of gestational age (weeks or months).

## Statistical Analysis

The average value of two measurements (OB and PT) was used to perform statistical assessment. Intraclass correlation coefficients (ICC) were utilised to evaluate the reliability between measurements of two researchers. Through one-way analysis of variance and post-hoc Bonferroni test, alterations in the length, width and area of the ganglion according to gestational age (weeks and months) were analysed. Student's t-test was employed to compare male and female values (independent sample t-test) and right and left values (dependent sample t-test). Pearson correlation coefficient test was used to show correlations between the ganglion length, width and area. Regression equations of these parameters were calculated with the simple linear regression test. Normality of quantitative values was evaluated with Shapiro-Wilk test. Variance homogeneity of the data was checked with Levene test. The p<0.05 was the significant level.

## RESULTS

Demographic features of the foetal subjects (weeks and months of gestation, number of the temporal bones, foot measurements, sex information) are shown in Table I. The ICC scores for parameters were calculated from 0.970 to 0.990 (p<0.001), which displayed that the inter-observer reproducibility was excellent. The findings were as follows:

- The ganglion size did not change according to the gestational age in weeks (Table I) and months (Table II).
- In terms of sexes or sides, the ganglion dimension was not significantly different (Table III).
- Weak positive correlation was found between the length and width (p=0.033, r=0.276), while strong positive correlations were observed between the length and area (p<0.001, r=0.762) and between the width and area (p<0.001, r=0.622).</li>
- Linear functions were calculated for the ganglion area as y=0.355 + 0.039 × weeks, for the length as y=0.636 + 0.025 × weeks and for the width as y = 0.634 + 0.017 × weeks (Figure 2A-C).

Table II: Morphometric Data of the Parameters According to the Gestational Months

Parameters	V <sup>th</sup> Month (n=18)	VI <sup>th</sup> Month (n=24)	VII <sup>th</sup> Month (n=12)	VIII <sup>th</sup> Month (n=6)	р
Length (mm)	1.17 ± 0.38	1.17 ± 0.35	1.23 ± 0.50	1.50 ± 0.51	0.329
Width (mm)	0.89 ± 0.23	1.09 ± 0.32	1.03 ± 0.27	1.17 ± 0.16	0.067
Area (mm²)	$1.10 \pm 0.49$	1.21 ± 0.54	1.35 ± 0.87	1.54 ± 0.61	0.423

#### Table III: Male-Female and Right-Left Comparisons

	Males (n=30)	Females (n=30)	р	Right (n=30)	Left (n=30)	р
Length (mm)	1.17 ± 0.43	1.26 ± 0.39	0.371	$1.19 \pm 0.44$	$1.24 \pm 0.38$	0.676
Width (mm)	1.04 ± 0.26	1.02 ± 0.31	0.823	1.00 ± 0.29	1.06 ± 0.28	0.398
Area (mm <sup>2</sup> )	1.21 ± 0.52	1.27 ± 0.70	0.718	1.12 ± 0.52	1.35 ± 0.68	0.142

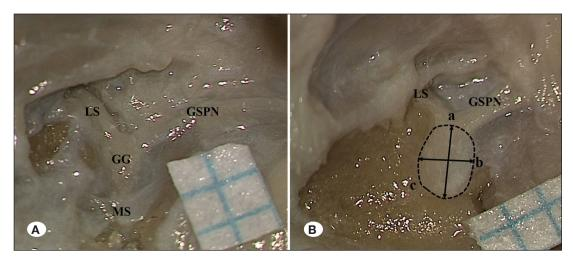

**Figure 1:** Geniculate ganglion (GG) and its parameters (a: length, b: width and c: area). LS, labyrinthine segment of the facial nerve; MS, meatal segment of the facial nerve; GSPN, greater superficial petrosal nerve.

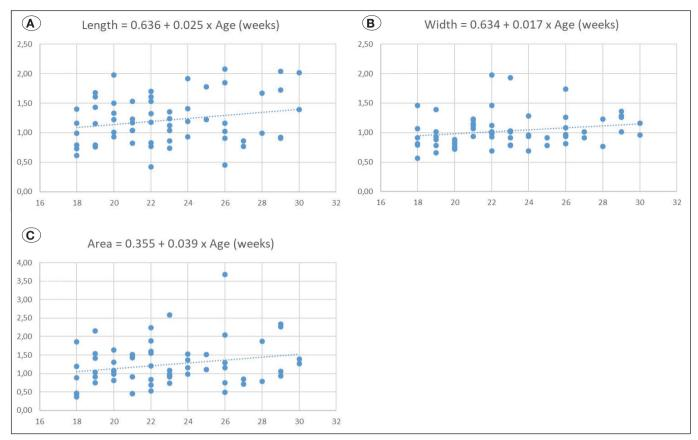

Figure 2: Linear regression line of the geniculate ganglion length (A), width (B) and area (C).

## DISCUSSION

This study revealed that the ganglion size including its length, width and area did not change in foetuses aged 18–30 weeks of gestation.

Ramsay Hunt syndrome (15), geniculate neuralgia (9), Bell's palsy (7), tumours such as meningiomas (8), conductive hearing loss (1) and arachnoid cyst (19) may be listed as pathological entities associated with the ganglion. Changes in the normal anatomy of the GG may be used as a sign in the diagnosis of some of these pathologies (1,18). For instance, Ames et al. found enlargement at the GG fossa owing to the ganglion venous malformation during the evaluation of computed tomography images of a 9-year-old boy with conductive hearing loss (1). In their patient (36 patients aged 12-65 years with traumatic facial paralysis)-control (107 subjects aged 4-83 years) study, Mu et al. explained that the ganglion dimension of the patients (1.9  $\pm$  0.3 and 2.2  $\pm$  0.4 mm for the transverse and vertical diameter, respectively) was greater than that of controls  $(1.3 \pm 0.3 \text{ and } 1.4 \pm 0.3 \text{ mm for})$ the transverse and vertical diameters, respectively) (18). In this scope, Beger et al. proposed further algebraic investigations of ganglion dimensions to determine its abnormalities observed during the diagnosis of conditions such as vascular malformations or traumatic facial paralysis (3). Therefore, the regression formulas calculated for the ganglion area, length and width may help guess the dimension of the GG.

The mean values of the ganglion length (mean range, 1.76-2.35 mm), width (mean range, 1.29-1.86 mm) and area (mean age, 3.87-4.38 mm<sup>2</sup>) were presented in previous adult studies (7,10,12) (Table IV). Moreover, Beger et al. measured the length, width and area in paediatric subjects as follows: 2.09  $\pm 0.37$  mm, 1.58  $\pm 0.29$  mm and 3.45  $\pm 0.89$  mm<sup>2</sup>, respectively (3). Our mean data related to the ganglion length (mean, 1.21  $\pm$  0.41 mm; range, 0.42–2.08 mm), width (mean, 1.03  $\pm$  0.28 mm; range, 0.57-1.98 mm) and area (mean,  $1.24 \pm 0.61$  mm<sup>2</sup>; range, 0.36-3.68 mm<sup>2</sup>) was smaller than the average values obtained from adults (7,10,12) and children (3). However, Dobozi examined histological samples of 24 paediatric and adult subjects aged 11-82 years and measured the ganglion length and width as 1.09 mm and 0.76 mm, respectively (9). In another histological examination conducted on foetuses aged 15-40 weeks of gestation, Ge and Spector reported an average length of 0.97 mm (range, 0.33-1.20 mm) and average width of 0.32 mm (range, 0.12-0.56 mm) (10). The finding that the length and width data in these two studies (9,10) were smaller than our measurements and those of previous studies might have been caused by the reduction of plasticity in the ganglion content due to histological chemicals used. We observed that the ganglion dimension did not vary according to gestational age (18-30 weeks in utero). This observation was compatible with the interpretation of Ge and Spector, who declared that the ganglion growth was completed before 15 weeks of gestation (10). Nevertheless,

Table IV: The Morphom	etric Data	a of GG Includi	ing Its Length, Wic	dth and Area (n	nean ± SD, mir	ı-max	Table IV: The Morphometric Data of GG Including Its Length, Width and Area (mean ± SD, min-max) in the Previous Studies		
Studies	Years	Region	Samples	Age	Methods	۲	Area (mm²)	Length (mm)	Width (mm)
Celik et al. (7)	2017	Turkey	P without BP	40.3±21.3 y	CT scans*	34		ı	1.61±0.25 (1.31-2.35)
Dobozi (9)	1975	1975 Switzerland	Cadavers	11-82 y	Histologic**	24	-	1.09	0.76
Ge and Spector (10)	1981	NSA	Fetuses	15-40 gw	Histologic**	40		0.97 (0.33-1.2)	0.32 (0.12-0.56)
			Cadavers	Adult	Dissection**	10		1.76 (1.2-2.25)	1.29 (0.9-1.95)
Mu et al. (18)	2012	China	P without TFP	4-83 y	CT scans*	107	I	$1.4 \pm 0.3$	$1.3 \pm 0.3$
Hamzaoglu et al. (12)	2020	Turkey	Cadavers	45-92 y	CT scans*	20	$4.38 \pm 1.27$	$2.35 \pm 0.31$	$1.86 \pm 0.38$
					Dissection** 20	20	3.87 ± 1.23	$2.21 \pm 0.36$	$1.82 \pm 0.40$
Beger et al. (3)	2020	Turkey	P with CI	1-18 y	CT scans*	82	$3.45 \pm 0.89$	2.09 ± 0.37	$1.58 \pm 0.29$
				≤2 y		36	36 3.35 $\pm$ 0.66 (2.14-4.88) 2.07 $\pm$ 0.34 (1.55-2.91) 1.55 $\pm$ 0.25 (0.83-2.17)	2.07 ± 0.34 (1.55-2.91)	1.55 ± 0.25 (0.83-2.17)
				3-9 y		24	24 3.23 $\pm$ 1.02 (1.15-4.99) 1.99 $\pm$ 0.43 (1.09-2.55) 1.46 $\pm$ 0.28 (1.04-2.03)	1.99 ± 0.43 (1.09-2.55)	1.46 ± 0.28 (1.04-2.03)
				>9 y		22	22 3.85 $\pm$ 1.01 (2.35-5.65) 2.22 $\pm$ 0.33 (1.50-2.90) 1.74 $\pm$ 0.29 (1.15-2.22)	2.22 ± 0.33 (1.50-2.90)	1.74 ± 0.29 (1.15-2.22)

Ge and Spector also studied 10 cadaveric adult temporal bones and measured the ganglion length and width as 1.76 mm and 1.29 mm, respectively (10). In our opinion, the distinct difference between foetal and adult measurements in the study of Ge and Spector (10) shows that the ganglion size increases during childhood. Beger et al. performed computed tomography of the temporal bones of children aged 1-18 years and found that the ganglion fossa area and width were increasing after birth, but the length remained (3). Hamzaoğlu et al. compared the ganglion dimensions obtained from computed tomography (GG fossa measurements) and dissection (GG measurements) and reported no significant difference between the two measurements (12). In the light of these studies (3,10,12), we think that the ganglion enlarges with age in harmony with its fossa after birth.

Beger et al. stated that the data presented in previous morphometric studies were quite different (3). Possible reasons were as follows: a) individual determinants (temporal bone pneumatisation, jugular bulb position, mastoid apex development, etc.), b) study methodology (dissection, radiologic or histologic measurements) and c) demographic information (age, region, etc.) (2,3,20). For example, the length and width of the ganglion fossa on computed tomography in Chinese were smaller than those in Turkish (3.12.18). In addition, these two parameters in the foetal histological study of Ge and Spector (10) were smaller than those in our dissection work, probably due to methodological differences.

# CONCLUSION

palsy, gw: Gestational weeks, y: years, N: Number of temporal bones, CI: Cochlear implantation, \*: The measurements belonging to the

(0.42 - 2.08) 1.03  $\pm$  0.28 (0.57 - 1.98)

 $1.21 \pm 0.41$ 

(0.36-3.68)

 $1.24 \pm 0.61$ 

00

Dissection\*\*

18-30 gw

Fetuses

Turkey

2021

\*\*: The measurements belonging to the ganglion.

BP: Bell

paralysis,

Traumatic facial

P: Patients, TFP:

This study

ganglion fossa,

Our findings show that the ganglion is dimensionally shaped in the early stages of foetal life. This finding may be important for anatomists and embryologists in performing morphometric studies and in understanding the development of the GG and for neuro-otologists and neurosurgeons in achieving greater success in skull base surgeries.

## AUTHORSHIP CONTRIBUTION

Study conception and design: OD, OB, PT, AD, DUT Data collection: OD, OB, PT, DUT Analysis and interpretation of results: OD, ABO, YV, DUT

Draft manuscript preparation: OD, OB, AD, DUT

Critical revision of the article: OD, AD, YV, DUT

Other (study supervision, fundings, materials, etc...): OD, AD, ABO, DUT

All authors (OD, OB, PT, AD, ABO, YV, DUT) reviewed the results and approved the final version of the manuscript.

## REFERENCES

1. Ames JA, Levi JR, Johnston DR, Drake CA, Willcox TO, O'Reilly RC: Atypical presentation of geniculate ganglion venous malformation in a child: Conductive hearing loss without facial weakness. Int J Pediatr Otorhinolaryngol 76:1214-1216, 2012

- Beger O, Erdogan O, Kara E, Vayisoglu Y, Gorur K, Ismi O, Gayi S, Hamzaoglu V, Ozalp H, Dagtekin A, Bagdatoglu C, Ozturk AH, Talas DU: Morphometric properties of the facial canal in children: A retrospective computed tomography study. Int J Pediatr Otorhinolaryngol 124:59-67, 2019
- Beger O, Erdogan O, Kara E, Vayisoglu Y, Ismi O, Gorur K, Ozguvenli SB, Zereyalp R, Hamzaoglu V, Ozalp H, Bagdatoglu C, Talas DU: Growth dynamic of the geniculate ganglion in children: A retrospective computed tomography study. Surg Radiol Anat 42:307-314, 2020
- Beger O, Karagul MI, Koc T, Kayan G, Cengiz A, Yilmaz SN, Olgunus ZK: Effects of different cadaver preservation methods on muscles and tendons: A morphometric, biomechanical and histological study. Anat Sci Int 95:174-189, 2020
- Beger O, Koc T, Beger B, Ozalp H, Hamzaoglu V, Vayisoglu Y, Talas DU, Olgunus ZK: Multiple muscular abnormalities in a fetal cadaver with CHARGE syndrome. Surg Radiol Anat 41:601-605, 2019
- Beger O, Koc T, Karagul MI, Ozdemir DL, Muduroglu F, Cintacioiu DG, Le HT, Vayisoglu Y, Yılmaz SN, Olgunus ZK, Talas DU: Evaluation of the stapedial tendon growth dynamic in human fetuses. Surg Radiol Anat 41:833-839, 2019
- Celik O, Eskiizmir G, Pabuscu Y, Ulkumen B, Toker GT: The role of facial canal diameter in the pathogenesis and grade of Bell's palsy: A study by high resolution computed tomography. Braz J Otorhinolaryngol 83:261-268, 2017
- da Arriba A, Lassaletta L, Pérez-Mora RM, Gavilán J: A new entity in the differential diagnosis of geniculate ganglion tumours: Fibrous connective tissue lesion of the facial nerve. Acta Otorrinolaringol Esp 64:240-242, 2013
- Dobozi M: Surgical anatomy of the geniculate ganglion. Acta Otolaryngol 80:116-119, 1975
- Ge XX, Spector GJ: Labyrinthine segment and geniculate ganglion of facial nerve in fetal and adult human temporal bones. Ann Otol Rhinol Laryngol 90:1-12, 1981

- 11. Hall GM, Pulec JL, Rhoton AL Jr: Geniculate ganglion anatomy for the otologist. Arch Otolaryngol 90:568-571, 1969
- Hamzaoglu V, Beger O, Erdogan O, Kara E, Vayisoglu Y, Taghipour P, Ozalp H, Karatas D, Avci E, Dagtekin A, Bagdatoglu C, Ozturk AH, Talas DU: Radioanatomic assessment of the geniculate ganglion dehiscence and dimension: A cadaveric study. World Neurosurg 134:e913-e919, 2020
- Isaacson B, Vrabec JT: The radiographic prevalence of geniculate ganglion dehiscence in normal and congenitally thin temporal bones. Otol Neurotol 28:107-110, 2007
- Jufas N, Bance M: Endoscopically-assisted transmastoid approach to the geniculate ganglion and labyrinthine facial nerve. J Otolaryngol Head Neck Surg 46:53, 2017
- Kansu L, Yilmaz I: Herpes zoster oticus (Ramsay Hunt syndrome) in children: Case report and literature review. Int J Pediatr Otorhinolaryngol 76:772-776, 2012
- Lee HK, Lee EH, Lee WS, Kim WS: Microsurgical anatomy of the perigeniculate ganglion area as seen from a translabyrinthine approach. Ann Otol Rhinol Laryngol 109:255-257, 2000
- Lee HK, Lee WS: Microsurgical anatomy of the perigeniculate ganglion area as seen from the middle cranial fossa approach. Ann Otol Rhinol Laryngol 112:531-533, 2003
- Mu X, Quan Y, Shao J, Li J, Wang H, Gong R: Enlarged geniculate ganglion fossa: CT sign of facial nerve canal fracture. Acad Radiol 19:971-976, 2012
- Sagardoy T, de Mones E, Bonnard D, Darrouzet V, Franco-Vidal V: Arachnoid cyst of the fallopian canal and geniculate ganglion area: Our experience of 9 cases. Clin Otolaryngol 42:461-466, 2017
- Talas DU, Beger O, Koc T, Hamzaoglu V, Ozalp H, Mavruk M, Yildirim C, Guzelyuz I, Vayisoglu Y, Uzmansel D, Farsak M, Dagtekin A: Morphometric properties of the facial nerve in fetal temporal bones. Int J Pediatr Otorhinolaryngol 116:7-14, 2019