Cavernous Hemangioma of the Cavernous Sinus: A Case Report

Kavernöz Sinüs Kavernöz Hemangiomu: Olgu Sunumu

ABSTRACT

A case with giant cavernous hemangioma in the cavernous sinus is reported. The patient had a 5-month history of headache and visual symptoms. Computerized tomography (CT) and magnetic resonance imaging (MRI) studies demonstrated a lesion of the cavernous sinus in the left middle fossa. Only a biopsy of the cavernous malformation of cavernous sinus was performed during the first surgery because of uncontrollable haemorrhage during surgery. After the operation, radiation therapy was performed. Five years later, the lesion was totally removed because of its gradual enlargement. The second surgery was uncomplicated except for partial third nerve palsy. Ten years after the operation, the patient was in good health and there was no recurrence of the cavernous angioma.

KEY WORDS: Cavernous malformation, Cavernous sinus, Magnetic resonance imaging, Radiation therapy, Surgery

ÖΖ

Kavernöz sinüsde dev kavernöz hemangiom olan bir olgu bildirilmektedir. Hasta beş aydır başağrısı ve görme şikayetlerine sahipti. Bilgisayarlı tomografi ve manyetik rezonans görüntüleme incelemeleri sol orta fossada kavernöz sinüsde yer alan bir lezyonu gösterdi. İlk cerrahi girişim esnasında, kavernöz malformasyonla uyumlu lezyondan kaynaklanan ve kontrol edilemeyen bir kanama olması nedeniyle sadece biyopsi alındı. İlk operasyondan sonra hastaya radyoterapi yapıldı. Fakat lezyonun tedrici olarak büyümesi nedeniyle, ilk operasyondan beş yıl sonra tekrar cerrahi girişim yapılarak total eksizyon yapıldı. Ameliyattan sonra sadece üçüncü sinir parezisi vardı. Olgunun on yıl sonraki kontrolunde klinik olarak ek problem yoktu ve control MRG'de lezyon saptanmadı.

ANAHTAR SÖZCÜKLER: Cerrahi tedavi, Kavernöz malformasyon, Kavernöz sinus, Manyetik rezonans görüntüleme, Radyoterapi

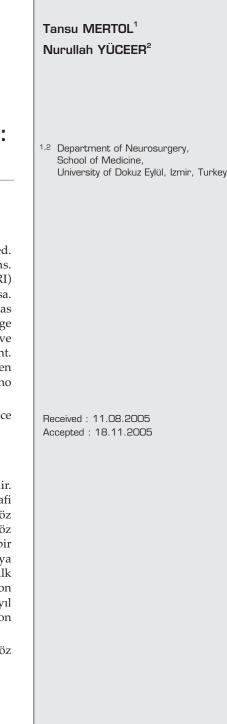

Correspondence address Nurullah YÜCEER

Dokuz Eylül Üniversitesi, Tıp Fakültesi, Nöroşirürji Bölümü, Balcova, 35340 Izmir, TURKEY Phone.: +90 (312) 412 3306 Fax : +90 (312) 278 8802 E-mail : nurullah.yuceer@deu.edu.tr

INTRODUCTION

Cerebral vascular malformations are classified as arteriovenous malformation, venous angioma, cavernous malformation and capillary telengiectasia (22). Cavernous malformations make up of 5 to 10% of all central nervous system vascular malformations (22,25). Intracranial cavernous malformations may be intracerebral or extracerebral. Cerebral cavernous malformations frequently occur in the sylvian fissure and brain stem (11,22,25,30).

Intracranial extracerebral cavernous malformations (ECCMs) are rare vascular malformations. ECCMs make up approximately 1% of intracranial cavernous malformations (2,4,34). The most common localization for ECCMs is the middle cranial fossa (8,13,14,17,19,24,33). Treatment of middle cranial fossa cavernous malformations is difficult when compared with cerebral cavernous malformations and has high morbidity and mortality due to surgical complications.

In this study, we report a case with cavernous malformation in the cavernous sinus, mimicking a meningioma. The case is interesting because giant cavernous malformations of the cavernous sinus are rare. Cavernous malformations may grow up progressively in spite of radiation therapy. Treatment of growing cavernous sinus cavernous malformations is surgical removal.

CASE REPORT

First admission

A 33-year-old man was admitted with a 5-month history of headache and double vision. His neurological examination confirmed ptosis of the left eye and oculomotor paresis. The left pupil was dilated. A CT scan with contrast enhancement showed a hyperdense lesion located in the cavernous sinus (Figures 1A,1B). MR scans demonstrated a 2x2x2 cm homogeneously enhancing tumour which filled the left cavernous sinus, mimicking a meningioma or a cavernous angioma (Figures 1C,1D).

First operation

The preoperative diagnosis was a meningioma or a cavernous malformation of the cavernous sinus. The patient underwent a left frontotemporal craniotomy in the supine position with the head elevated. The left cavernous sinus was explored. The lesion was covered with dura. An incision of the lesion from the lateral wall of cavernous sinus was performed. Profuse bleeding from the vascular

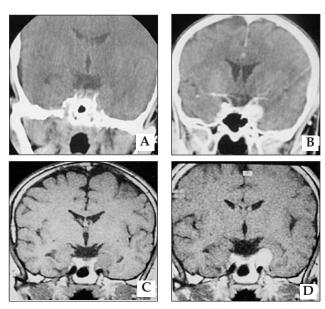

Figure 1: Coronal CT scans before (**A**) and after (**B**) i.v. contrast media injection reveal a 2x2x2 cm homogeneously enhancing lesion in the region of the left cavernous sinus. T1-weighted coronal MRI scans before (**C**) and after (**D**) i.v. Gadolinium injection show a 2x2x2 cm homogeneously enhancing lesion growing in the region of the left cavernous sinus.

lesion did not allow us to perform subtotal or total removal. The pathology result was a cavernous hemangioma. The postoperative course was uneventful. One month after the operation, cranial radiation therapy was performed at a dose of 5600 cGy. The patient was followed up with MR scans.

Second admission

Five years later, he was admitted again with increased complaints of headache, nausea, vomiting and double vision. His neurological examination confirmed a left oculomotor nerve palsy. MRI scans with and without gadolinium enhancement demonstrated a hyperintense, well-demarcated, dumbbell-shaped lesion measuring 6x6x7 cm which compressed and displaced the left carotid artery (Figures 2A,2B,2C). A left common carotid artery angiogram did not show a vascular stain.

Second operation

After the balloon occlusion test, the patient underwent a left frontotemporal recraniotomy. The sylvian fissure was widely dissected. After exposure of the optic nerves and the optic chiasm, the left internal carotid artery was traced to its exit from the cavernous sinus. The lesion was covered with dura. Swollen dura over the cavernous sinus was cut. The mass was seen to extend outward from the lateral

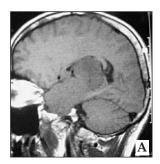

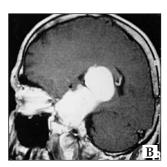

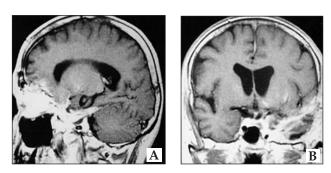

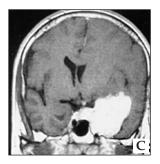

Figure 2: T1-weighted sagittal and coronal MRIs before (**A**) and after (**B** and **C**) i.v. Gadolinium injection demonstrating a lesion 6x6x7 cm in size 5 years after the first operation.

wall of the cavernous sinus, stretching the oculomotor nerve upward and medially and the first and second divisions of the 5th cranial nerve laterally. The cavernous sinus was entered through the lateral approach. The lateral wall was opened. An encapsulated, dark red, pulsating soft mass was exposed. The mass was extremely vascular. The lesion was reduced in size with bipolar coagulation, and removed piecemeal with tumour forceps. Despite bleeding from the mass, a complete excision was performed with preservation of vascular structures. However, the left oculomotor nerve could not be preserved and an interfasicular anastomosis of the left oculomotor nerve using a sural nerve graft was performed. The cavernous sinus was then packed with Gelfoam and Surgicell.

Follow-up

The patient's neurological examination revealed only a paresis of the third cranial nerve on the left side. The histopathological examination confirmed a cavernous hemangioma. Control MRI demonstrated total excision (Figures 3A,3B). Three years later, the patient's ptosis on the left eye was unchanged. However, medial movement of the left eye was present. Nine years later, there was no recurrence of the cavernous hemangioma on MRI images (Figures 4A,4B). Ten years after the operation, the patient's neurological examination showed that the ptosis had partially recovered.

Figure 3: T1-weighted sagittal (**A**) and coronal (**B**) MRIs with contrast enhancement after the second operation revealed no evidence of the lesion.

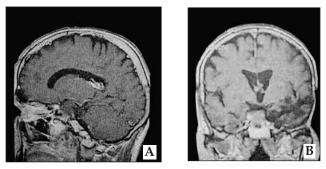

Figure 4: Nine years after the operation, there was no recurrence on T1-weighted MRIs with contrast (Fig.1A, sagittal and Fig.1B, coronal).

DISCUSSION

Cavernous malformations of the cavernous sinus are rare vascular lesions. Cavernous hemangiomas of the cavernous sinus have been reported mostly as case reports in the literature (3,5,6,7,8,9,10,13, 14,16,17,18,19,20,24,28,29,31,33,36). Cavernous malformations are seen equally among male and female patients. Male patients represent the majority of patients in the first 2 decades of life. Female patients seem to be more predisposed to haemorrhage, and typically haemorrhage in the middle decades of life (8,15,27,33).

Cavernous malformations of the cavernous sinus are usually associated with acute or subacute onset of visual symptoms such as diplopia, exophthalmos and decreased visual acuity (5,13,14,16,28,31,33,36). They may grow in size and also cause symptoms and signs related to compression of neural structures. Our case had both a subacute onset of visual symptoms and chronic compression of neural structures due to the mass of the cavernous malformation of the cavernous sinus.

The primary diagnostic tool for the cavernous malformations is MRI. MRI demonstrates a well-

demarcated, round or dumbbell-shaped, low to isointense mass lesion on T1-weighted images and an extreme high-intensity lesion on T2-weighted images (7,12,23,25,33,36). Plain skull radiographs and CT scans typically show bony erosion involving the dorsum sellae, posterior clinoid, orbital fissure, and floor of the middle fossa. Angiography shows no vascular stain or reveals early staining in the area of the cavernous sinus (24,33).

Some cavernous malformations may gradually enlarge, demonstrated by MRI follow-ups, as in our case. Some authors (11,30) have suggested that enlargement of the lesion may be due to reendothelialization within the haematoma (30) or to stimulation by the haematoma of connective tissue proliferation with neovascularization (11). Some studies have pointed out trends of aggressive clinical behaviour including pregnancy, familial or multiple forms of the disease, previous whole brain or stereotactic radiotherapy, incomplete lesion removal, and associated venous malformation (15,21,26,35). Some authors (1,26,27) have proposed that female hormonal factors are responsible for enlargement of cavernous angiomas. Behaviour of cavernous malformation after radiation therapy remains controversial. Maraire and Awad (15) reported that cavernous malformations did not become quiescent after radiation. Some authors have reported effectiveness of gamma knife radiosurgery for those who are not suitable for surgical excision or have residual tumour after surgery of ECCMs (6,9,18,20). Our case was a male, and MR scans demonstrated cavernous malformation measuring 2x2x2 cm in diameter in the cavernous sinus. He underwent a biopsy of the lesion. After the first operation, radiation therapy was performed. Five years later, the lesion reached a size of 6x6x7 cm on MR scan follow-ups, in spite of radiation therapy.

The surgical treatment of cavernous malformations in the cavernous sinus remains a challenge for the neurosurgeon, as there is a high and morbidity associated mortality with uncontrollable and massive haemorrhage during surgery (8,17,19,24,33,36). Total surgical removal of cavernous hemangiomas in the cavernous sinus is difficult because of profuse bleeding from the vascular lesion as in our case. Some authors (14,16,23,32) have attempted combined treatment with surgery and radiation therapy, as radical surgical treatment alone still presents a high risk of mortality and morbidity. In the presented case, only a biopsy could be taken from the intracavernous lesion because of massive haemorrhage during the operation. On follow-ups by MR scans, the lesion gradually grew and the patient's complaints increased and we decided to operate. Five years after the first operation, total removal of cavernous malformation in the cavernous sinus was successfully performed. Massive intraoperative bleeding from the cavernous angioma was controlled with bipolar coagulation and surgicell. Ten years after the operation, the patient was in good health and there was no recurrence of the cavernous hemangioma.

Cavernous malformations of the cavernous sinus should be carefully differentiated from meningiomas by the high signal that characterizes these lesions on T2-weighted MRI scans. This is unique for meningiomas, which appear more isodense than brain parenchyma on T2-weighted MRI images. This is an important imaging characteristic that should alert the surgeon to these notoriously vascular lesions that can bleed profusely at the time of surgical excision.

In conclusion, cavernous hemangiomas may progressively enlarge, as has been demonstrated by MRI scan follow-ups in our case. Symptomatic cavernous hemangiomas of the cavernous sinus should be removed because of growth of these cavernous angiomas.

REFERENCES

- Aiba T, Tanaka R, Koike T, Kameyama S, Takeda N, Komata T: Natural history of intracranial cavernous malformations. J Neurosurg 83: 56-59, 1995
- 2. Bristol R, A. Santoro and L. Fantozzi, Cavernoma of the cavernous sinus: case report. Surg Neurol 48 (1997), pp. 160–167.
- 3. Goel A, Nadkarni TD: Cavernous haemangioma in the cavernous sinus. Br J Neurosurg 9:77-80, 1995
- Eisenberg MB, Cavernous hemangiomas of the cavernous sinus. In: M.B. Eisenberg and O. Al-Merty, Editors, The Cavernous Sinus, Lippincott Williams & Wilkins, Philadephia (2000), pp. 315–319.
- Goto Y, Yamabe K, Aiko Y, Kuromatsu C, Fukui M: Cavernous hemangioma in the cavernous sinus. Neurochirurgia 36: 93-95, 1993
- Iwai Y, Yamanaka K, Nakajima H, Yasui T: Stereotactic radiosurgery for cavernous sinus cavernous hemangioma. Case report. Neurol Med Chir 39:288-290, 1999
- Katayama Y, et al: Magnetic resonance imaging of cavernous sinus cavernous hemangiomas. Neuroradiology 33: 118-122, 1991

- 8. Kawai K, Fukui M, Tanaka A, Kuramoto S, Kitamura K: Extracerebral cavernous hemangioma of the middle fossa. Surg Neurol 9: 19-25, 1978
- 9. Kida Y, Kobayashi T, Mori Y: Radiosurgery of cavernous haemangiomas in the cavernous sinus. Surg Neurol 56:117-123, 2001
- Kudo T, Ueki S, Kobayashi H, Torigoe H, Tadokoro M: Experience with the ultrasonic aspirator in a cavernous hemangioma of the cavernous sinus. Neurosurgery 24: 628-631, 1989
- 11. Ledoux MS, Aronin PA, O'drezin GT: Surgically treated cavernous angiomas of the brain stem: report of two cases and review of the literature. Surg Neurol 35: 395-399, 1991
- Lewis AI, Tew JM, Payner TD, Yeh HS: Dural cavernous angiomas outside the middle cranial fossa: A report of two cases. Neurosurgery 35: 498-504, 1994
- Linskey ME, Sekhar LN: Cavernous sinus hemangiomas: A series, a review, and an hypothesis. Neurosurgery 30: 101-107, 1992
- Lombardi D, Giovanelli M, de Tribolet N: Sellar and parasellar extra-axial cavernous hemangiomas. Acta Neurochir (Wien) 130:47-54, 1994
- Maraire JN, Awad IA: Intracranial cavernous malformations: Lesion behavior and management strategies. Neurosurgery 37:591-605, 1995
- Miserocchi G, et al: Cavernous hemangioma of the cavernous sinus. Complete disappearance of the neoplasma after subtotal excision and radiation therapy. Case report. J Neurosurg Sci 41: 203-207, 1997
- 17. Mori K, Handa H, Gi H, Mori K: Cavernomas in the middle fossa. Surg Neurol 14: 21-31, 1980
- Nakamura N, Shin M, Tago M, Terahara A, Kurita H, Nakagawa K, Ohtohomo K: gamma knife radiosurgery for cavernous hemangioma in the cavernous sinus. J Neurosurg (Suppl) 5:477-480, 2002
- 19. Namba S: Extracerebral cavernous hemangioma of the middle cranial fossa. Surgical Neurol 19:379-388, 1985
- Peker S, Kılıç T, Şengöz M, Pamir MN: Radiosurgical treatment of cavernous sinus cavernous haemangiomas. Acta Neurochir 146:337-341, 2004
- 21. Pozzati E, Acciarri N, Tognetti F, Marliani F, Giangaspero F: Growth subsequent bleeding, and de novo appearance of cerebral cavernous angiomas. Neurosurgery 38:662-670, 1996
- Russell DS, Rubinstein LJ: Pathology of Tumours of the Nervous System. Fifth edition. London, Melbourne: Edward Arnold. 1989, pp 731-736

- Rigamonti D, Drayer BP, Johnson PC, Hadley MN, Zabramski J, Spetzler RF: The MRI appearance of cavernous malformations (angiomas). J Neurosurg 67:518-524, 1987
- 24. Rigamonti D, Pappas CTE, Spetzler RF, Johnson PC: Extracerebral cavernous angiomas of the middle fossa. Neurosurgery 27: 306-310, 1990
- 25. Rigamonti D, Spetzler RF, Johnson PC, Drayer BP, Carter LP, Uede T: Cerebral vascular malformations. BNI Quarterly 3: 18-27, 1987
- 26. Robinson JR, Awad IA, Little JR: Natural history of the cavernous angioma. J Neurosurg 75: 709-714, 1991
- Robinson JR, Awad IA, Magdinec M, et al: Factors predisposing to clinical disability in patients with cavernous malformations of the brain. Neurosurgery 32: 730-736, 1993
- 28. Rosenblum B, Rothman AS, Lanzieri C, Song S: A cavernous sinus cavernous hemangioma. J Neurosurg 65: 716-718, 1986
- 29. Sawamura Y, de Tribolet N: Cavernous hemangioma in the cavernous sinus: Case report. Neurosurgery 26: 126-128, 1990
- Scott MR, Barnes P, Kupsky W, Adelman LS: Cavernous angiomas of the central nervous system. J Neurosurg 76: 38-46, 1992
- Sepehrnia A, Tatagiba M, Brandis A, Samii M, Prawitz RH: Cavernous angioma of the cavernous sinus: Case report. Neurosurgery 27: 151-155, 1990
- 32. Shibata S, Mori K: Effect of irradiation therapy on extracerebral hemangioma in the middle fossa:report of three cases. J Neurosurg 67:919-922, 1987
- Suzuki Y, Shibuya M, Baskaya MK, Takakura S, Yamamoto M, Saito K, Glazier S, Sugita K: Extracerebral cavernous angiomas of the cavernous sinus in the middle fossa. Surg Neurol 45:123-132, 1996
- Zabramski JM, Awasthi D, Extra-axial cavernous malformations. In: I.A. Award and D.L. Barrow, Editors, Cavernous Malformations, American Association of Neurological Surgeons, Park Ridge, IL (1993), pp. 133–144.
- Zabramski JM, Washer DM, Spetzler RF, Johnson B, Golfinos J, Drayer BP, Brown B, Rigamonti D, Brown G: The natural history of familial cavernous malformations: Results of an ongoing study. J Neurosurg 80:422-432, 1994
- Zhou LF, Mao Y, Chen L: Diagnosis and surgical treatment of cavernous sinus hemangiomas: an experience of 20 cases. Surg Neurol 60:31-7, 2003